

UCLouvain

Secteur des Sciences de la santé
Faculté de Médecine
Cours WMDS ANAT 1311 (BAC3)
Année académique 2021-2022

20 octobre 2021

Neuroanatomie radiologique

Pr. Thierry DUPREZ



Module 7: anatomie vasculaire cérébrale



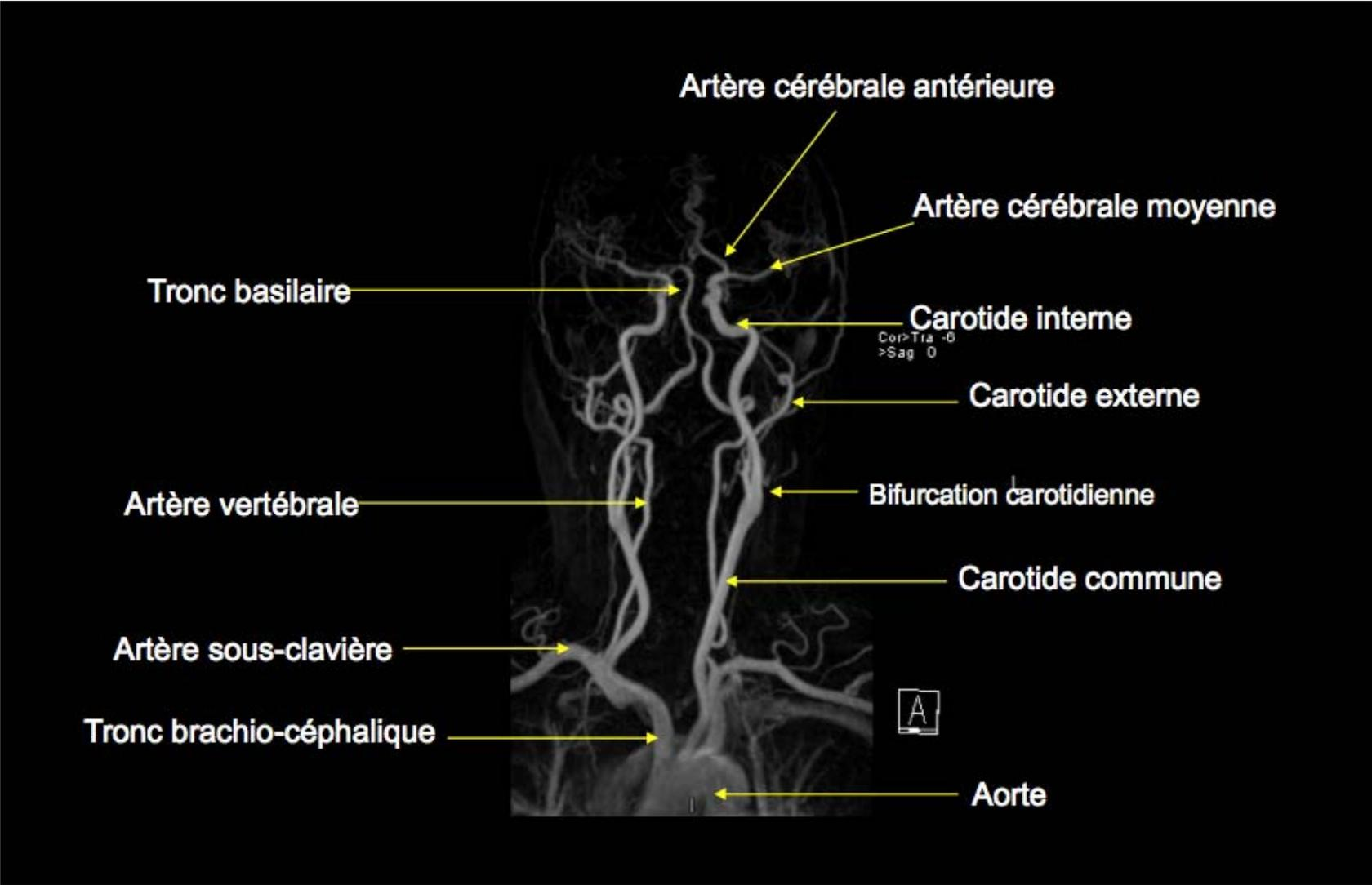

**Carotide intracrânienne
(siphon carotidien)**

Carotide externe

Carotide interne

Carotide commune

Crosse aortique

Vertébrale intracrânienne

Vertébrale cervicale

Sous-clavière





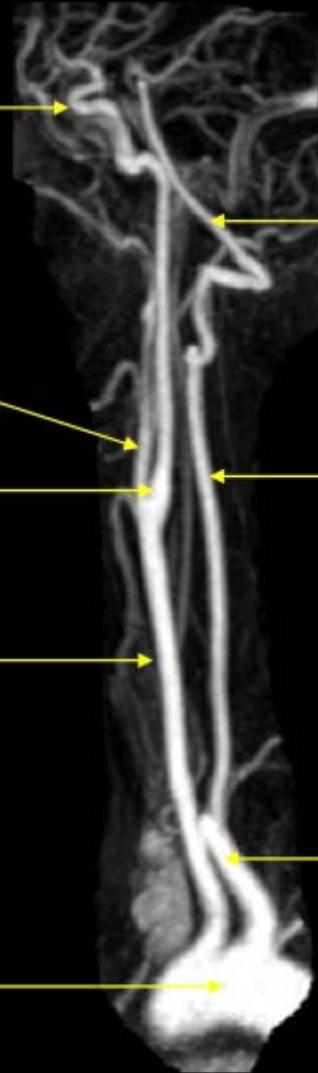

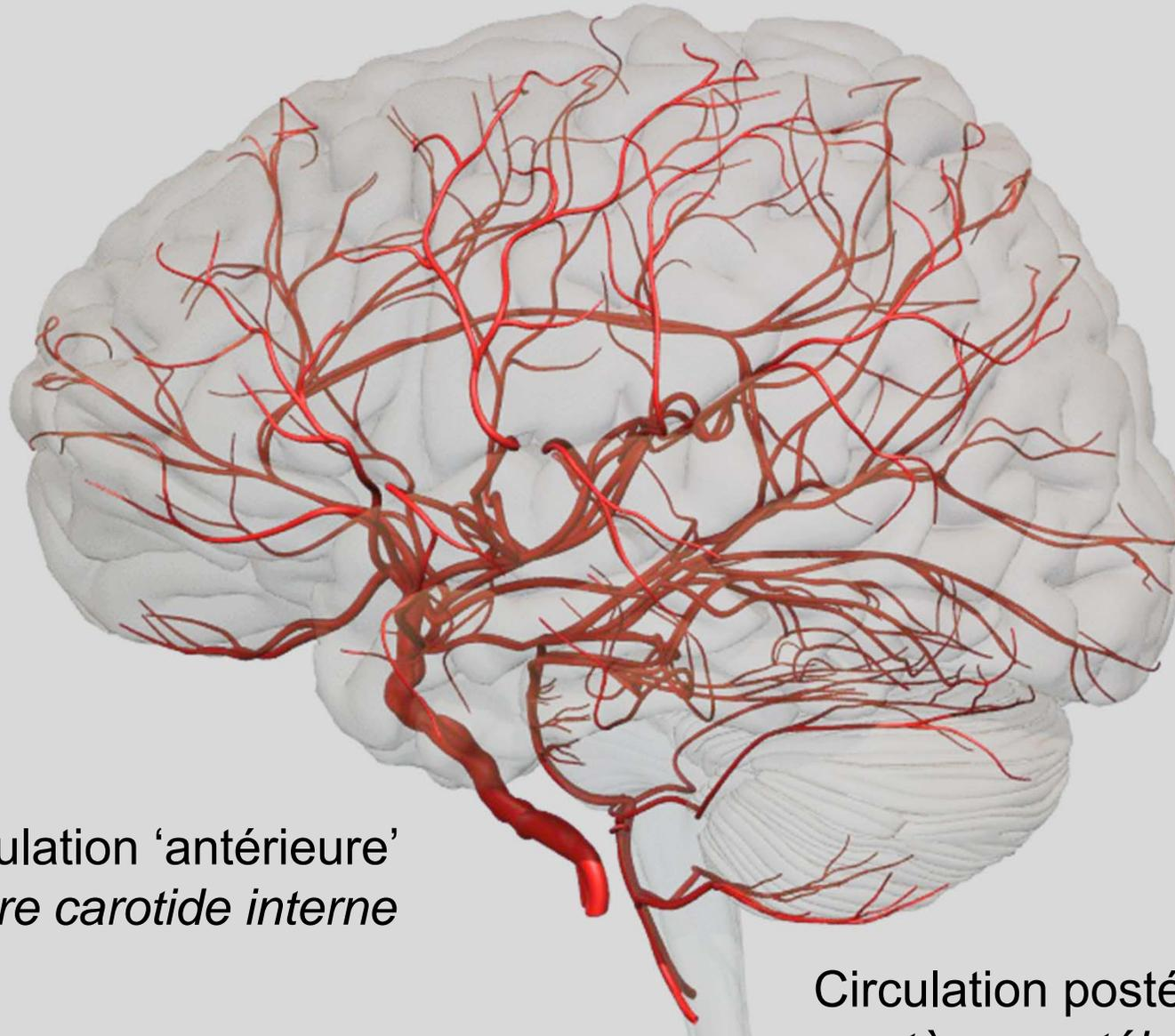

Circulation 'antérieure'
artère carotide interne

Circulation postérieure
artères vertébrales

ACA

Artère Cérébrale Antérieure

'T' carotidien

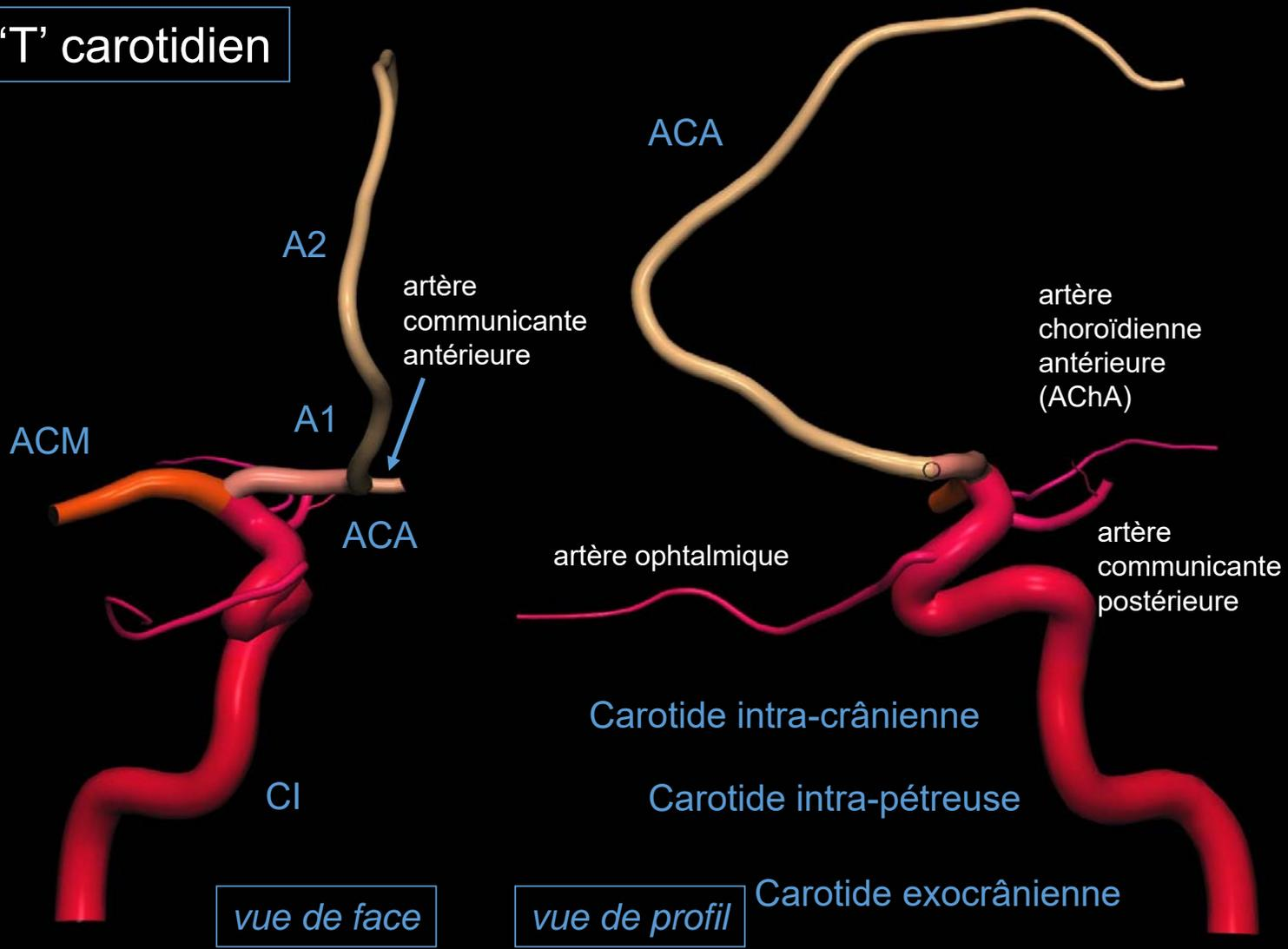

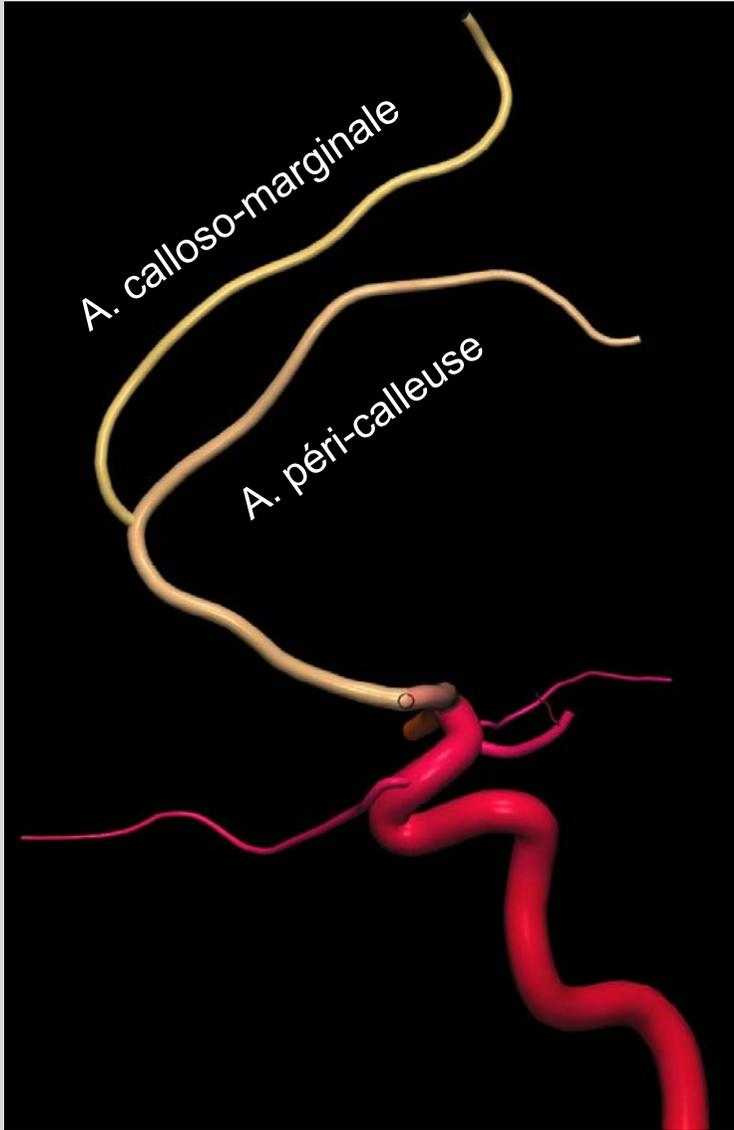

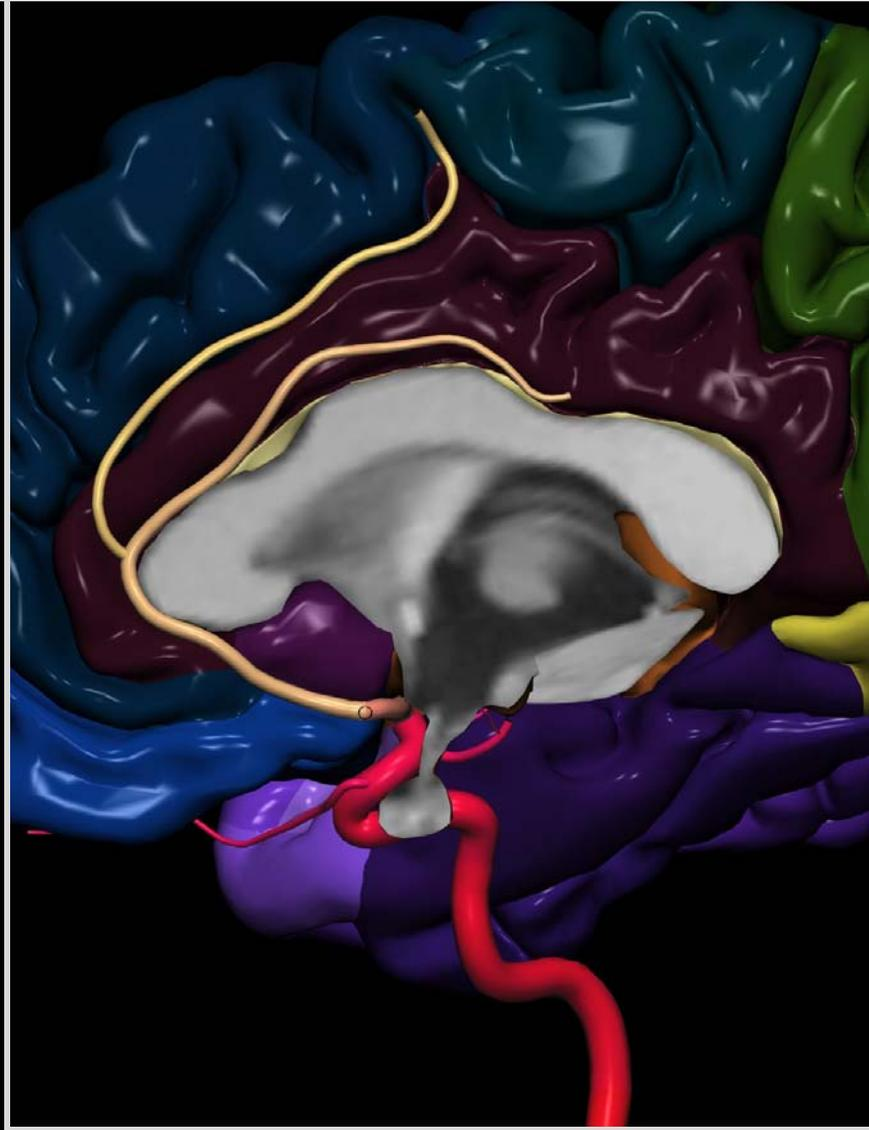

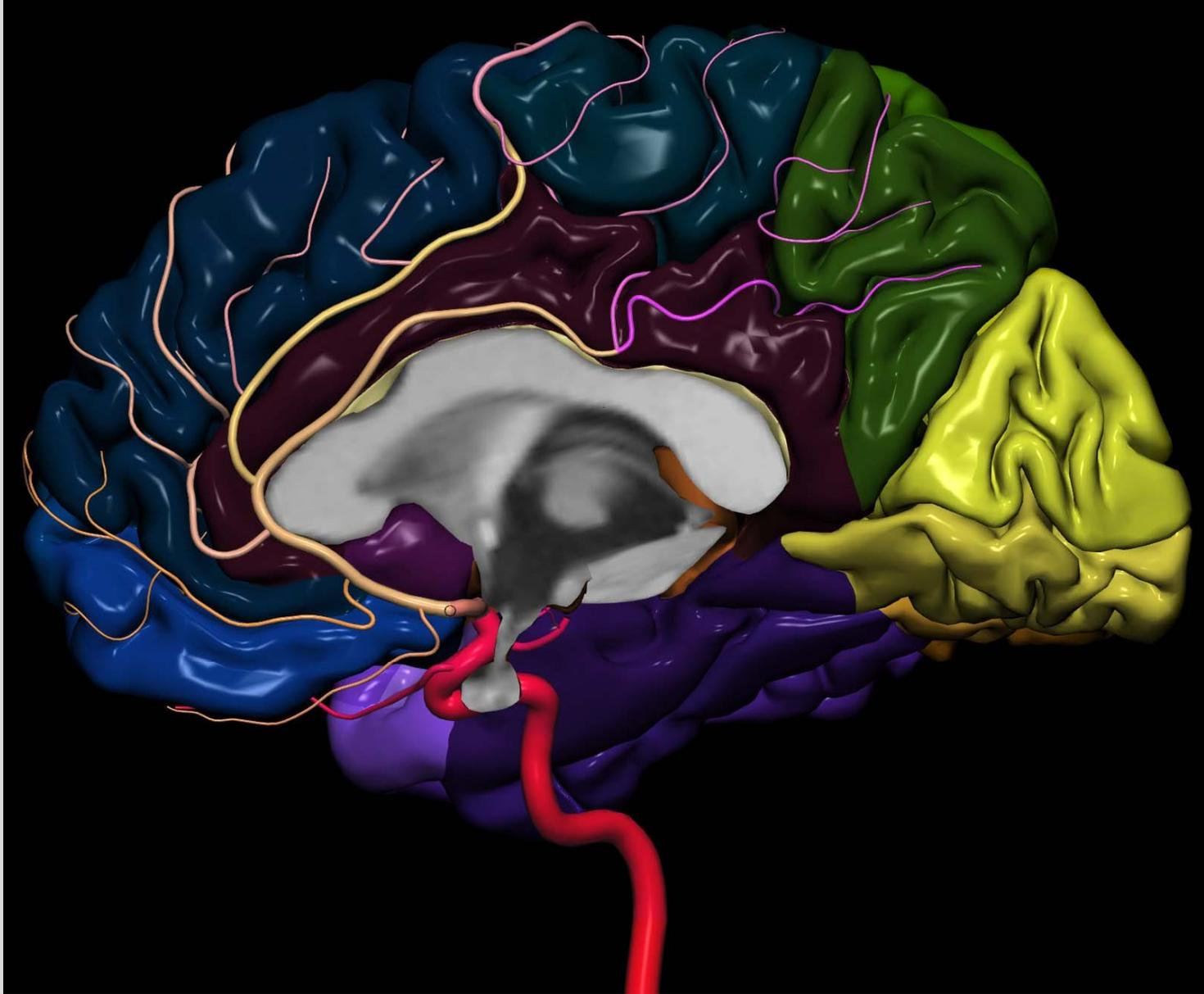

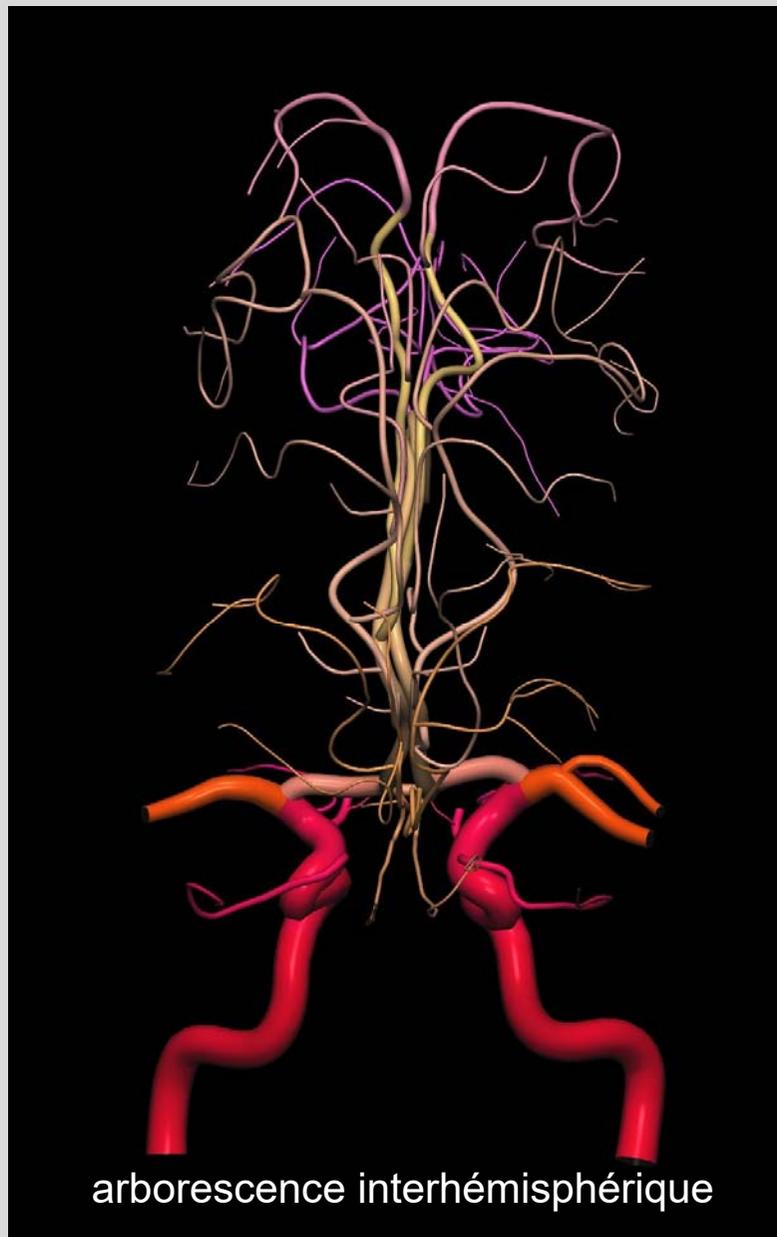

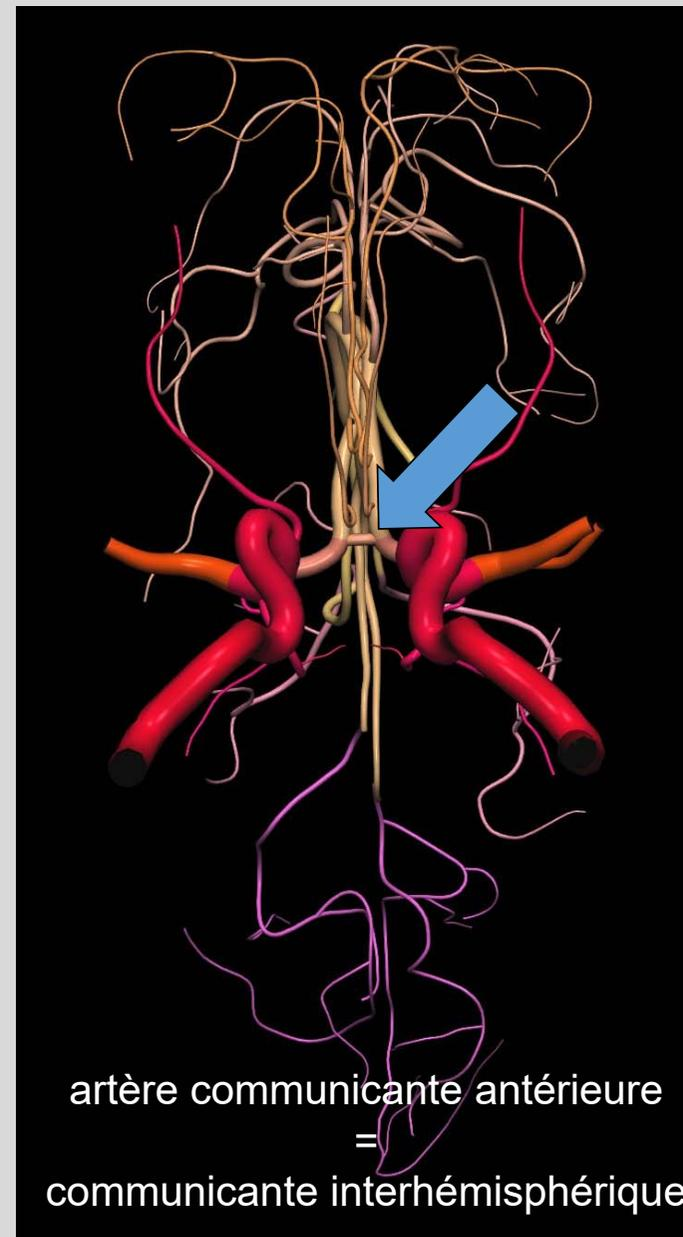

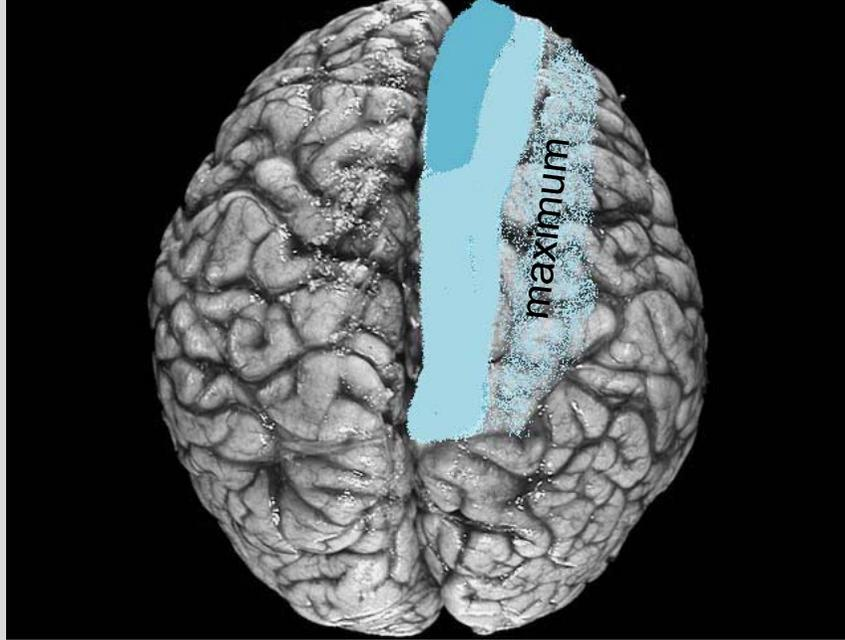

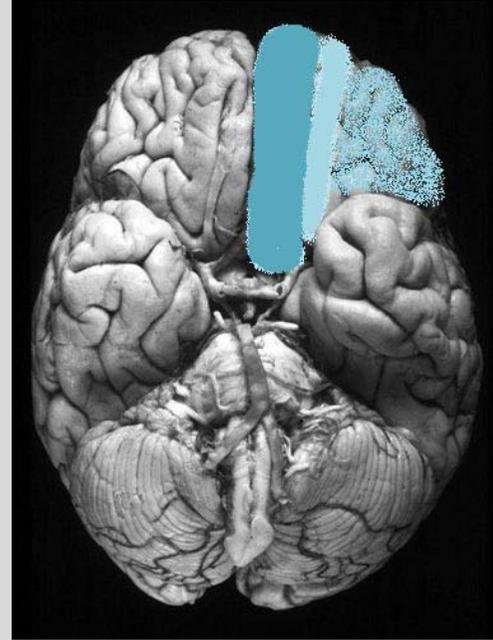

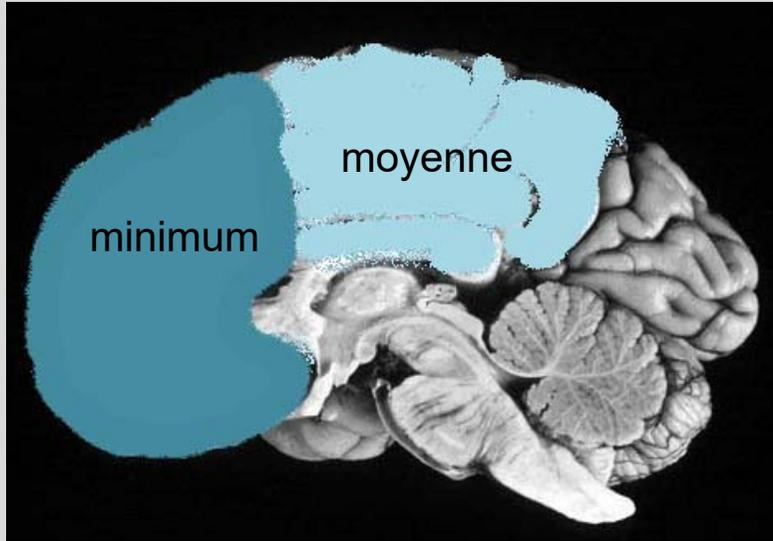

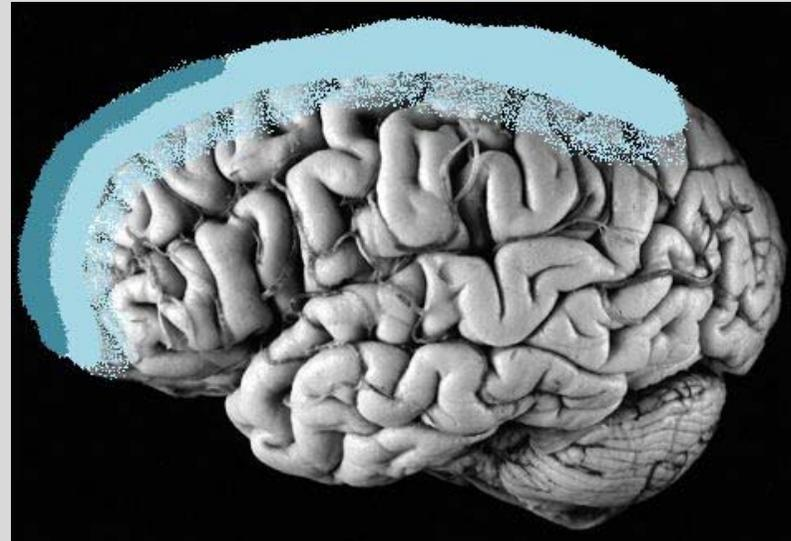

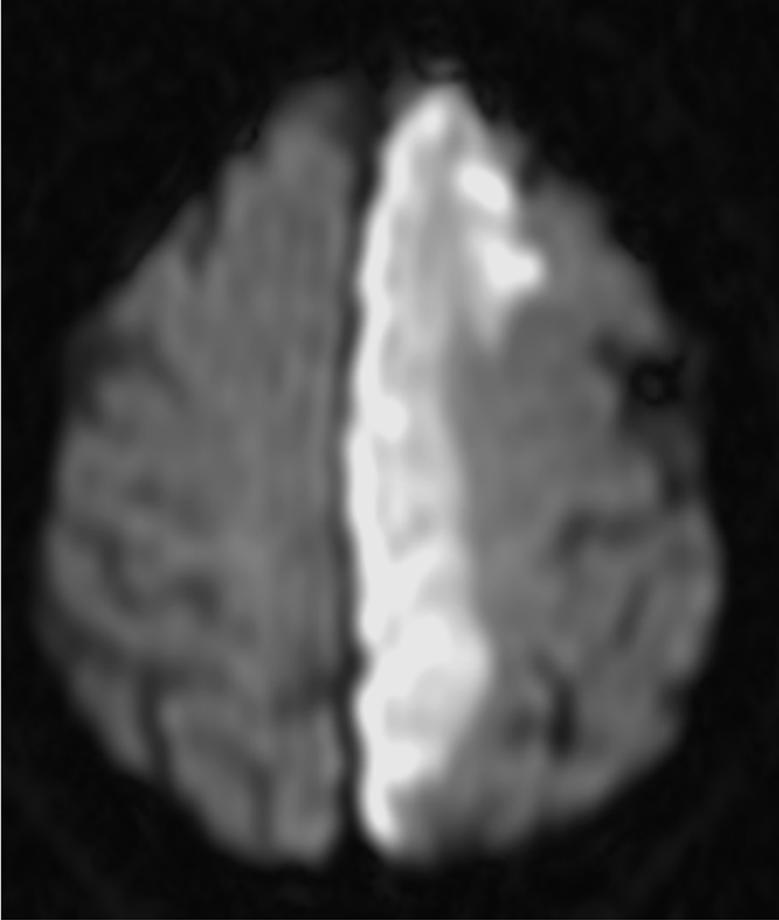

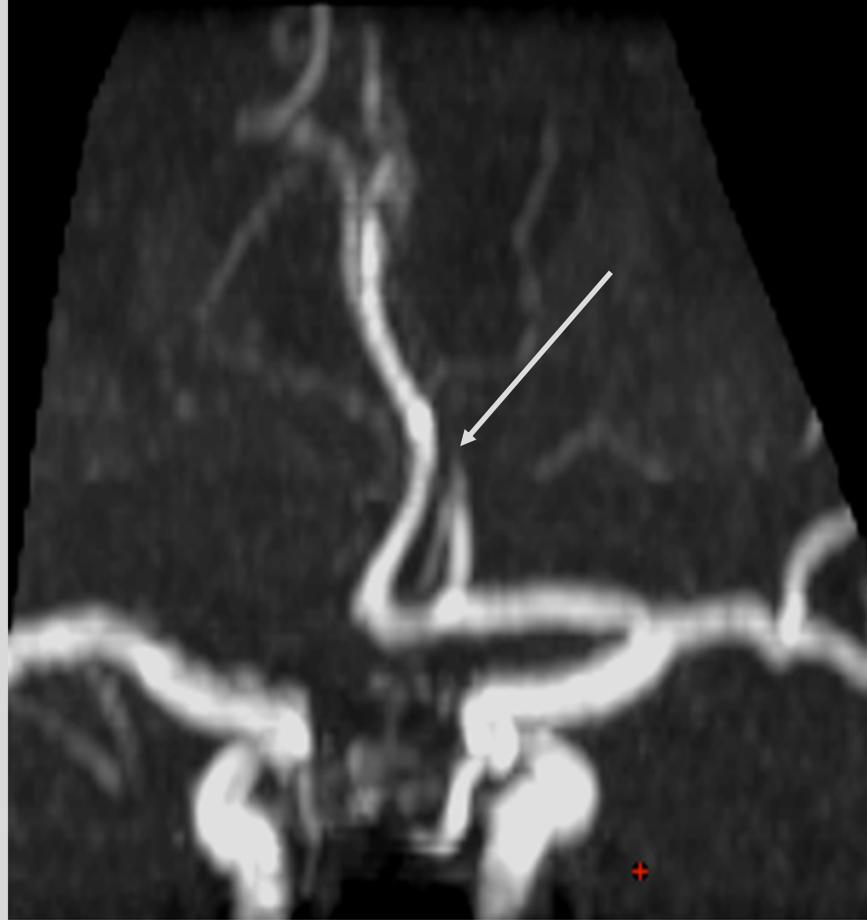

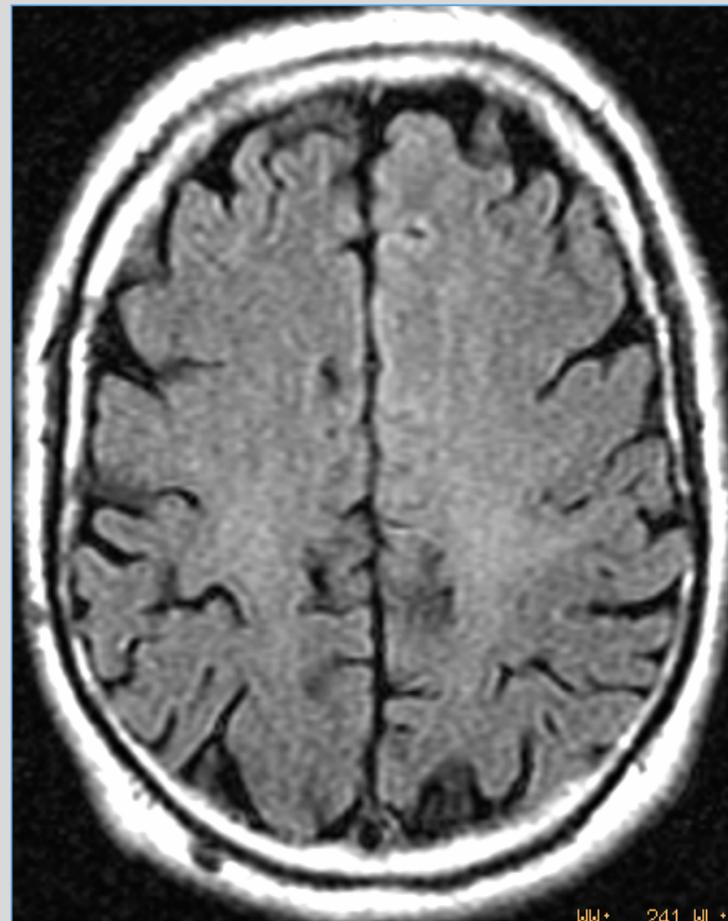

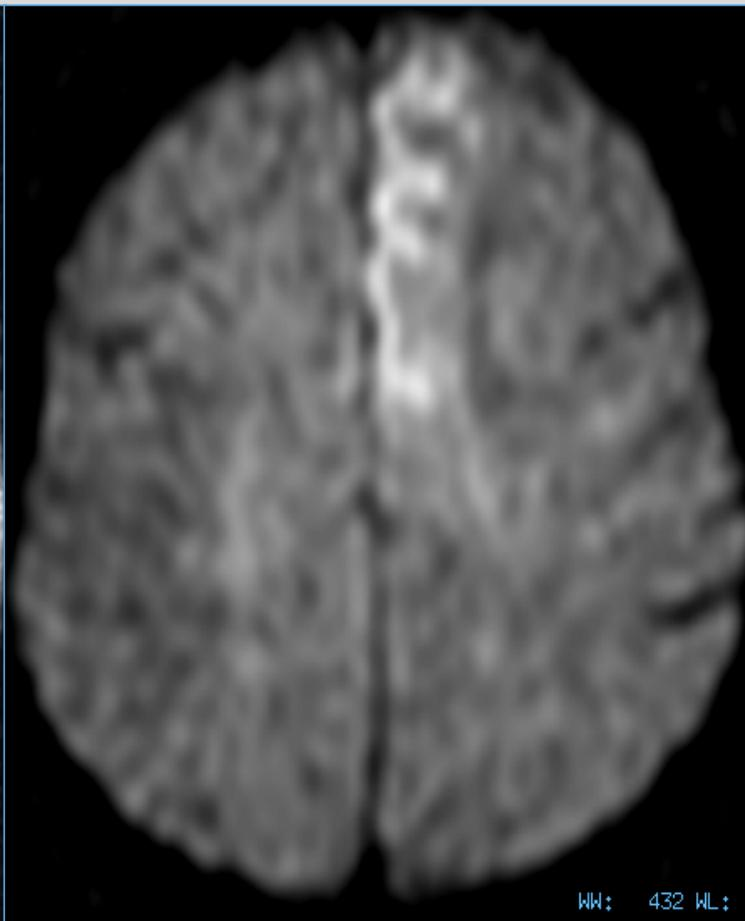

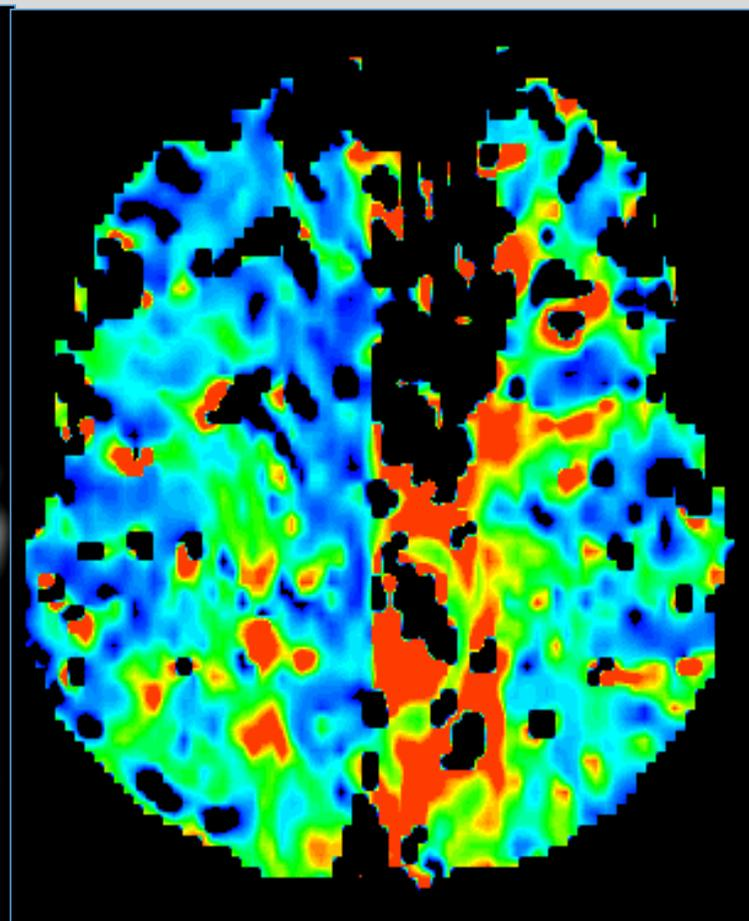

ACM

Artère Cérébrale Moyenne

Vue de face

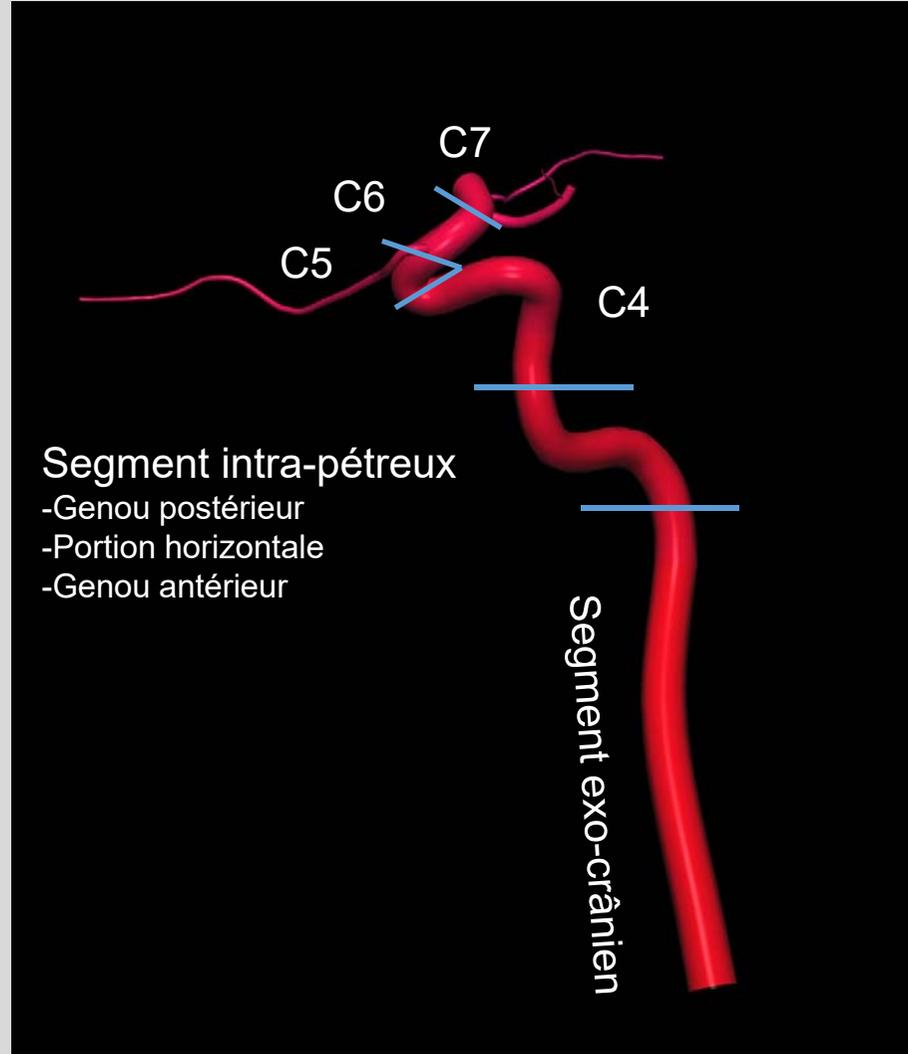

Vue de profil

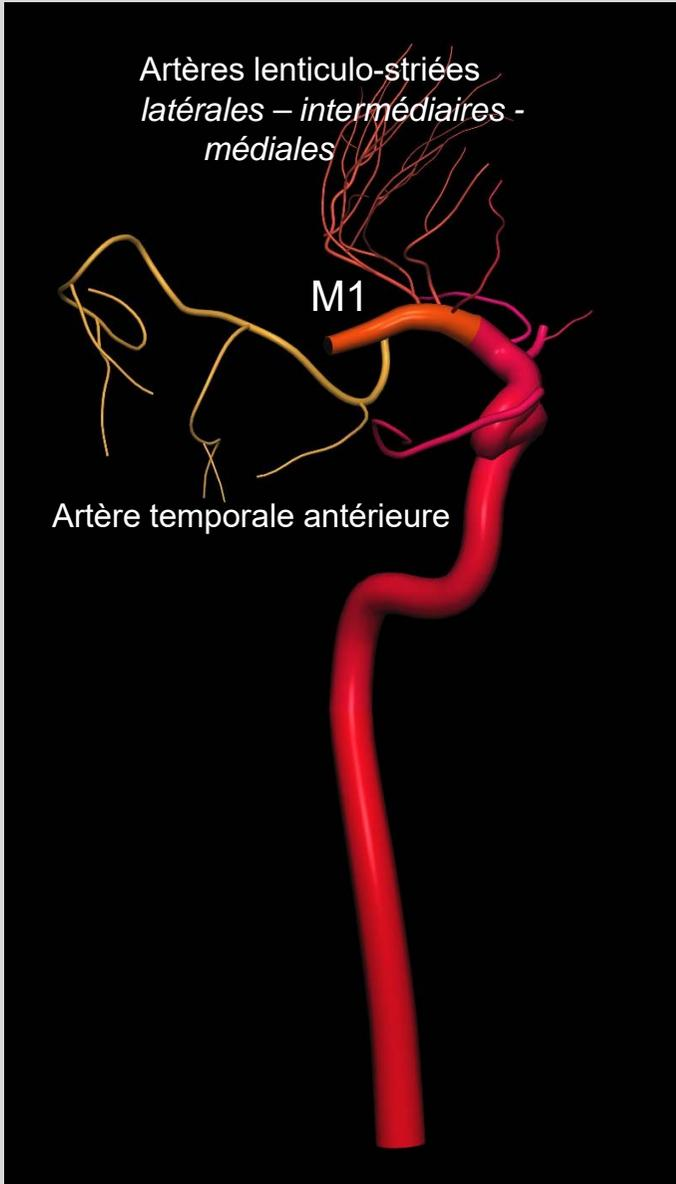

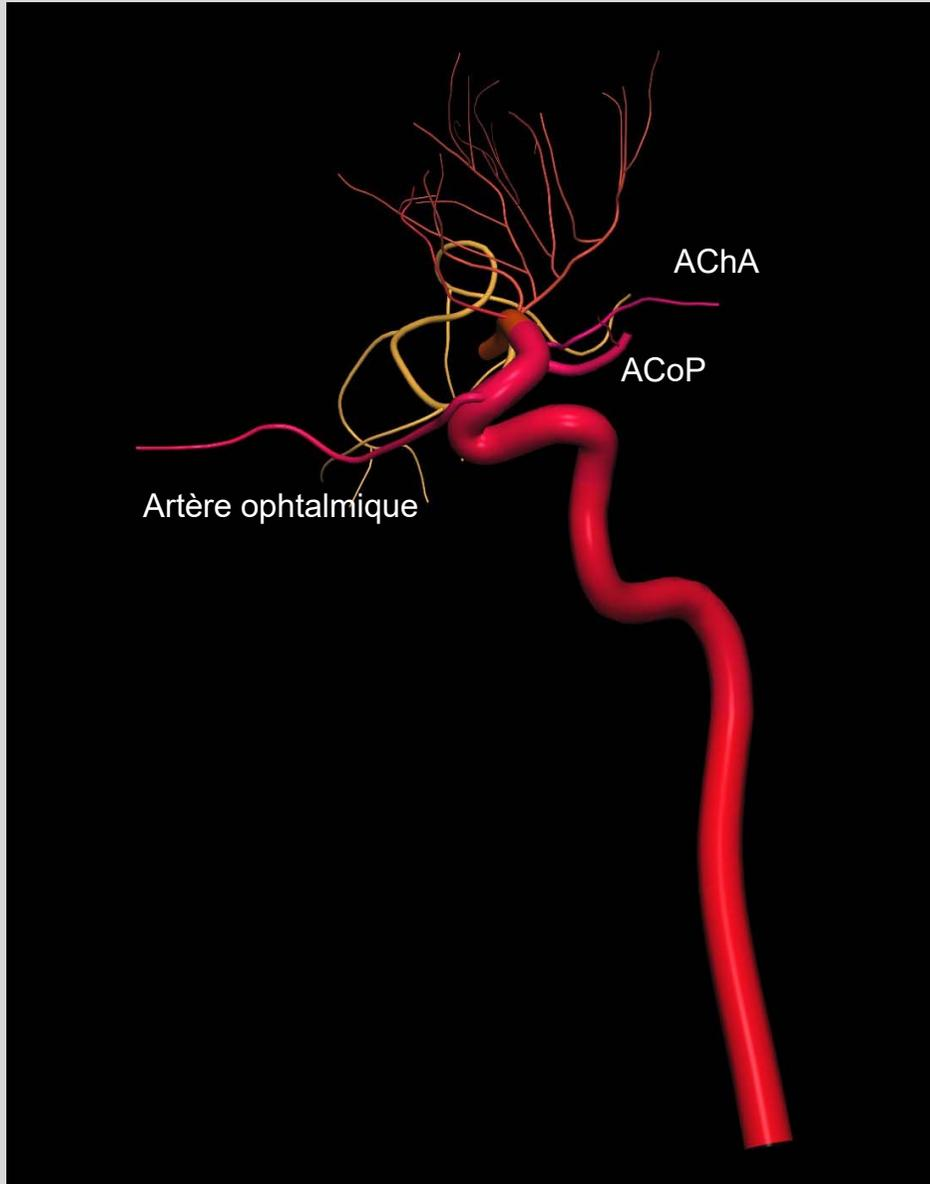

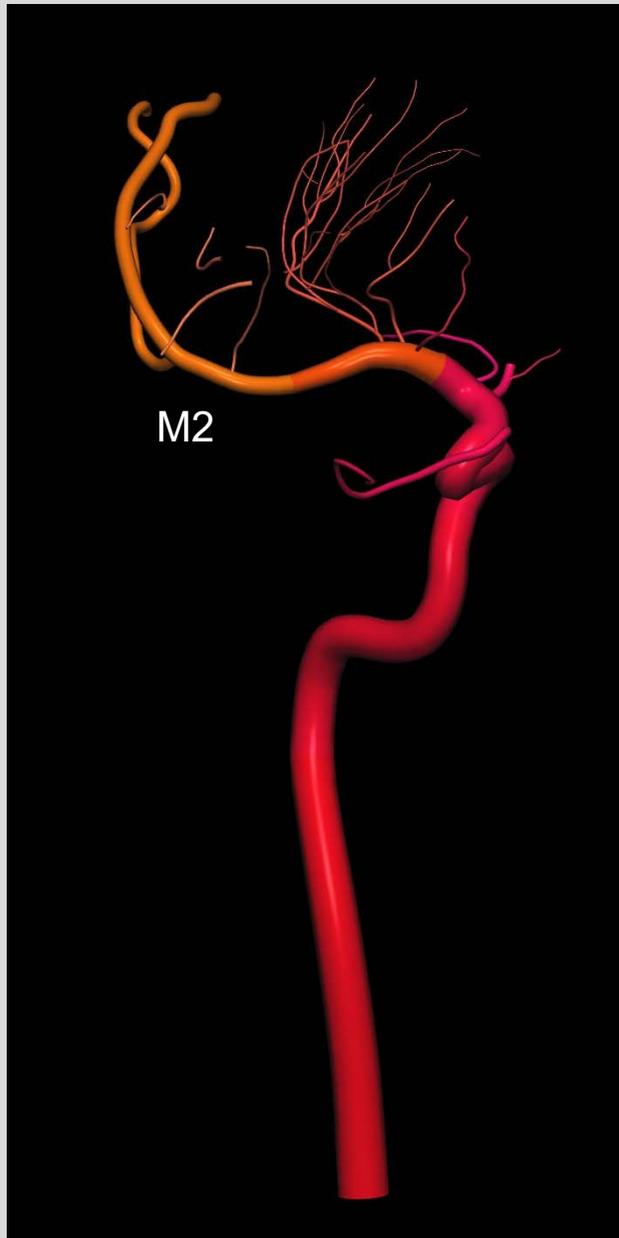

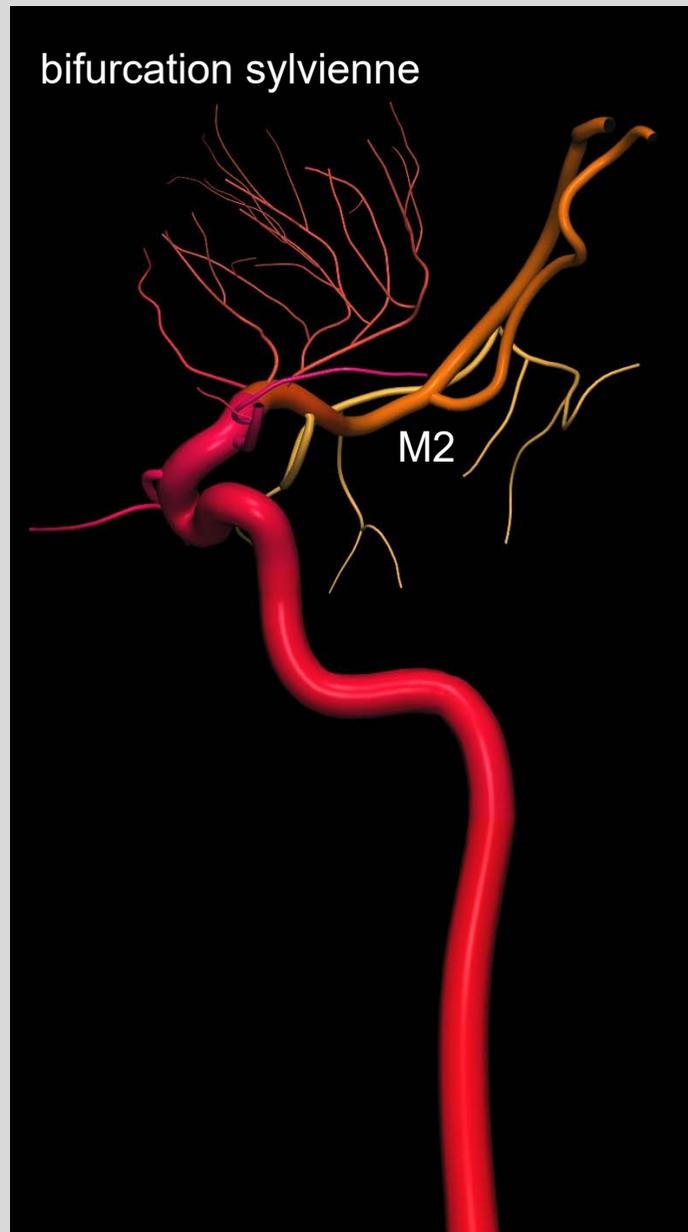

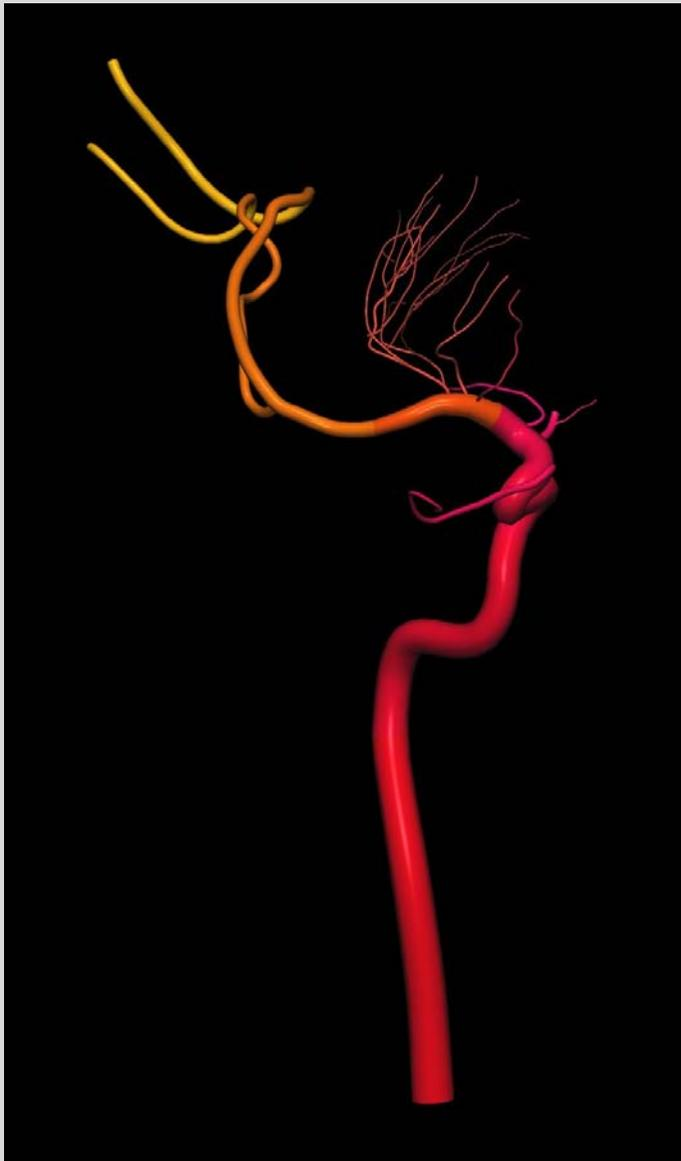

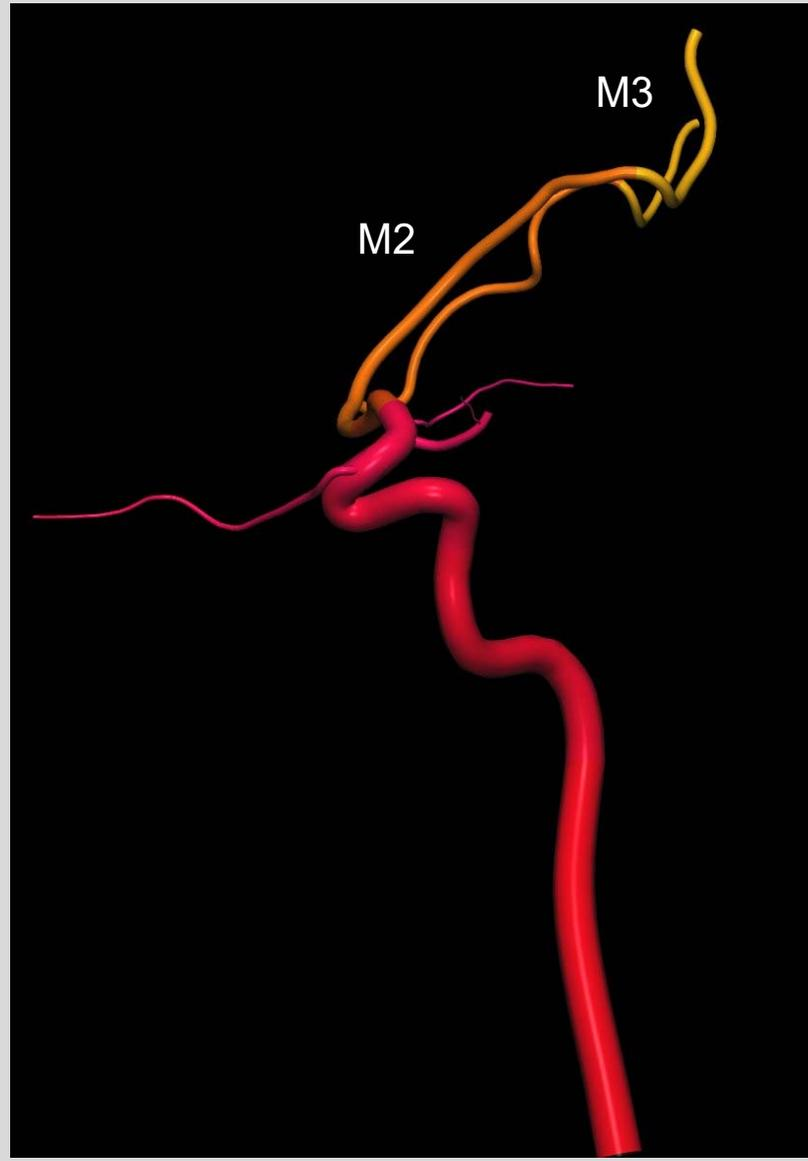

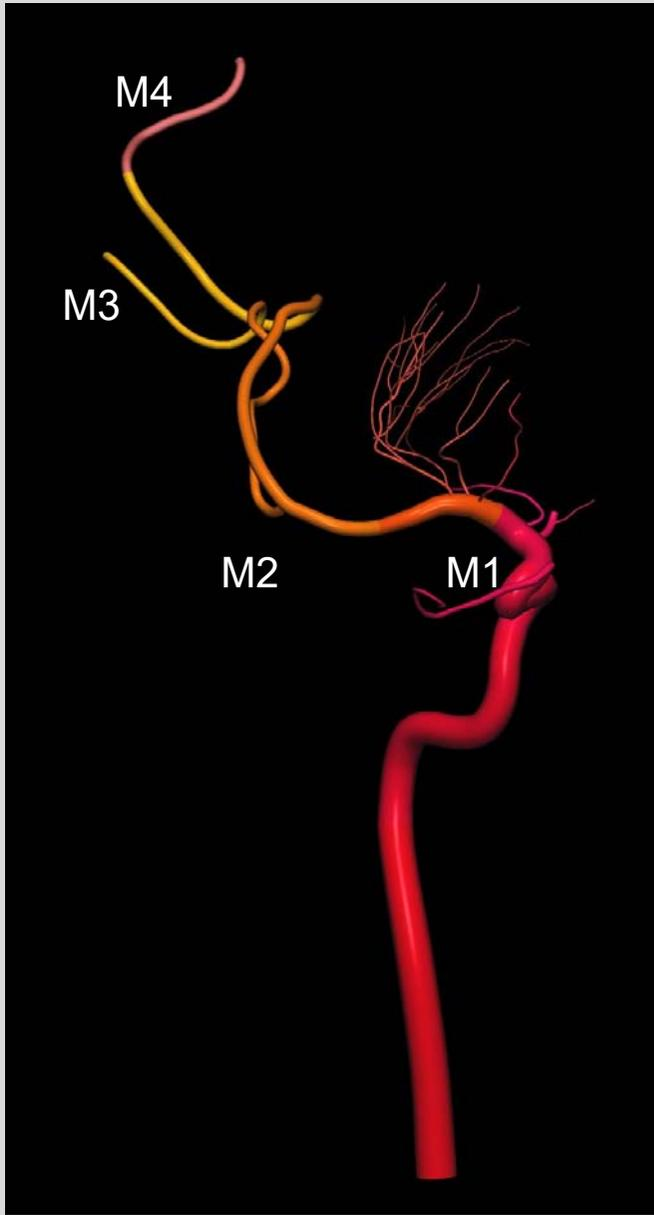

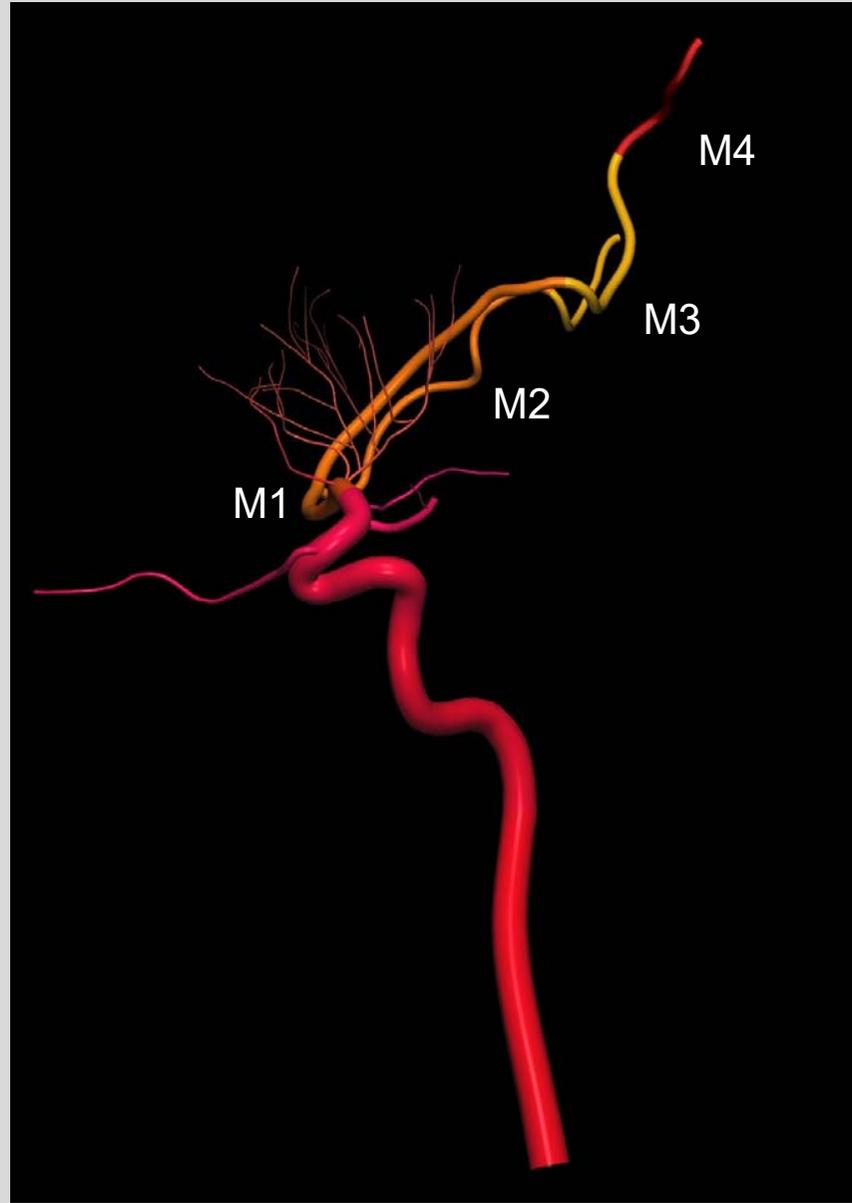

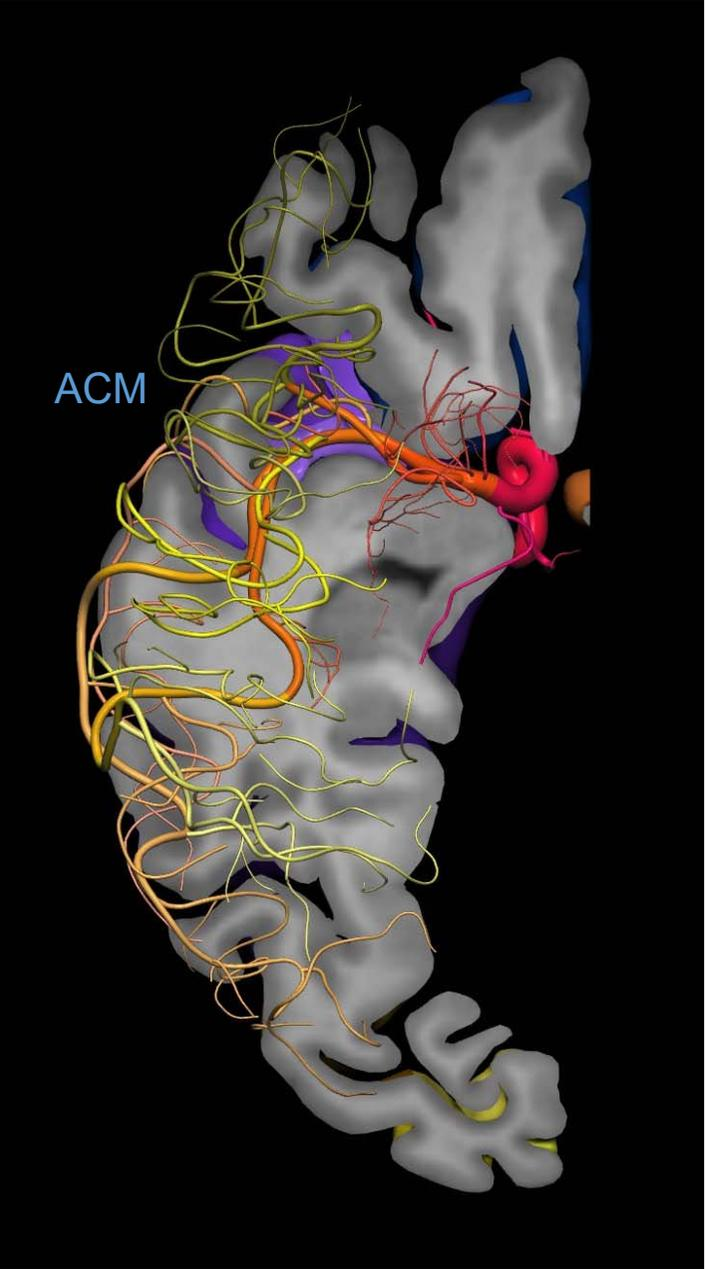

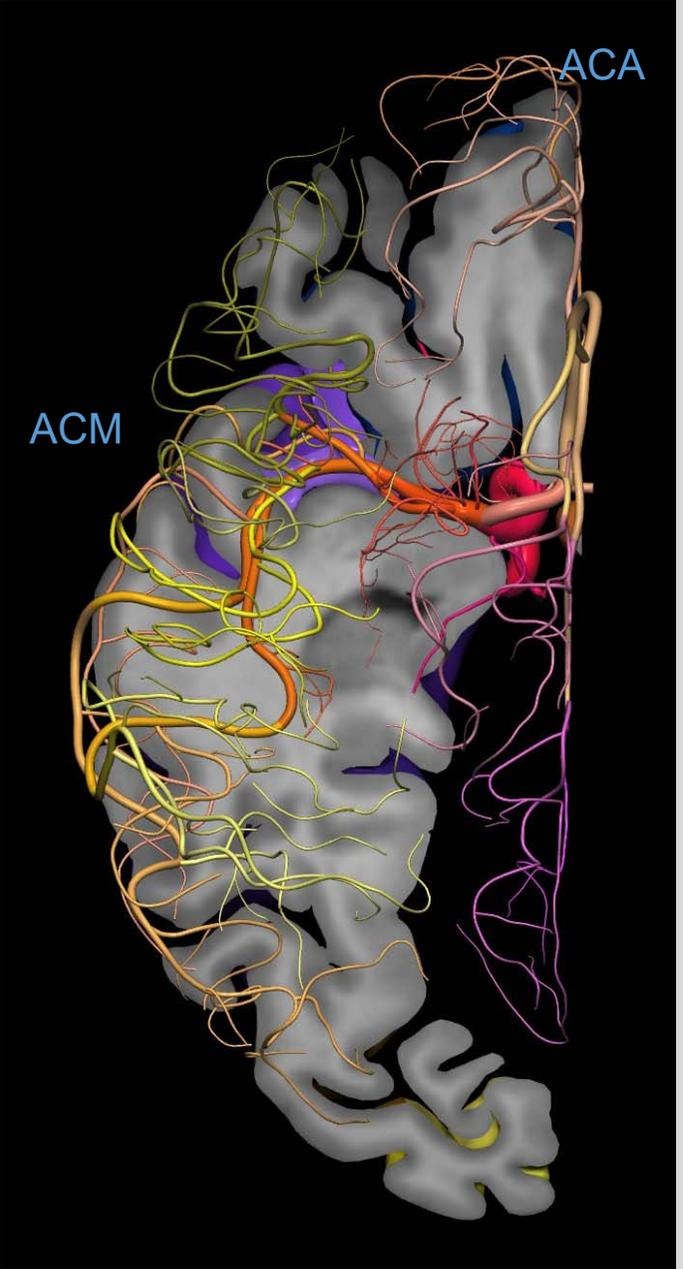

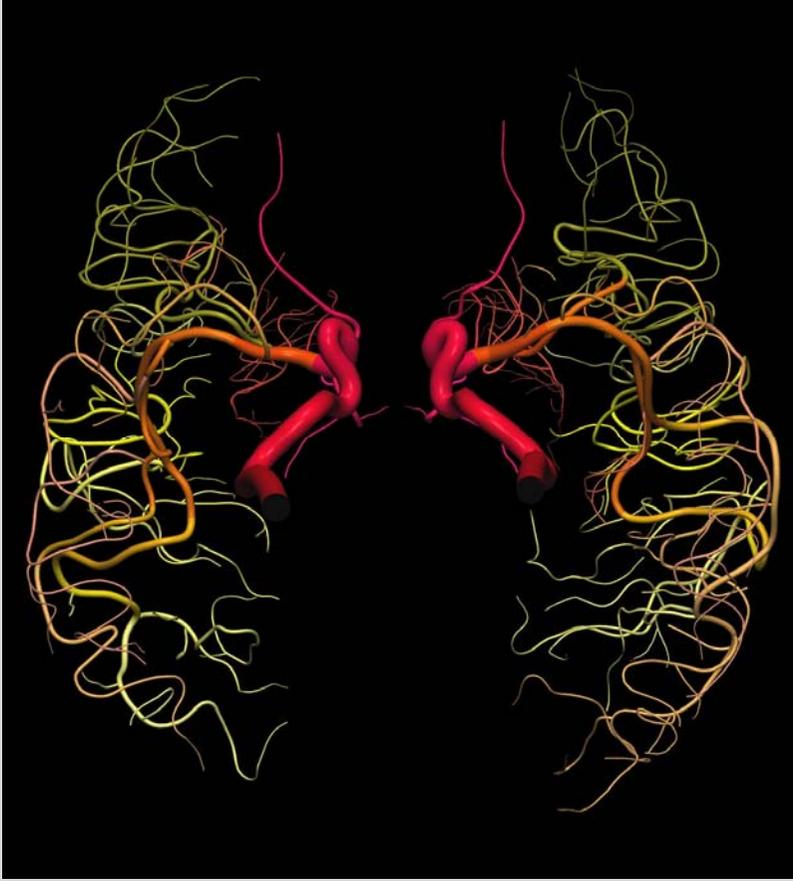

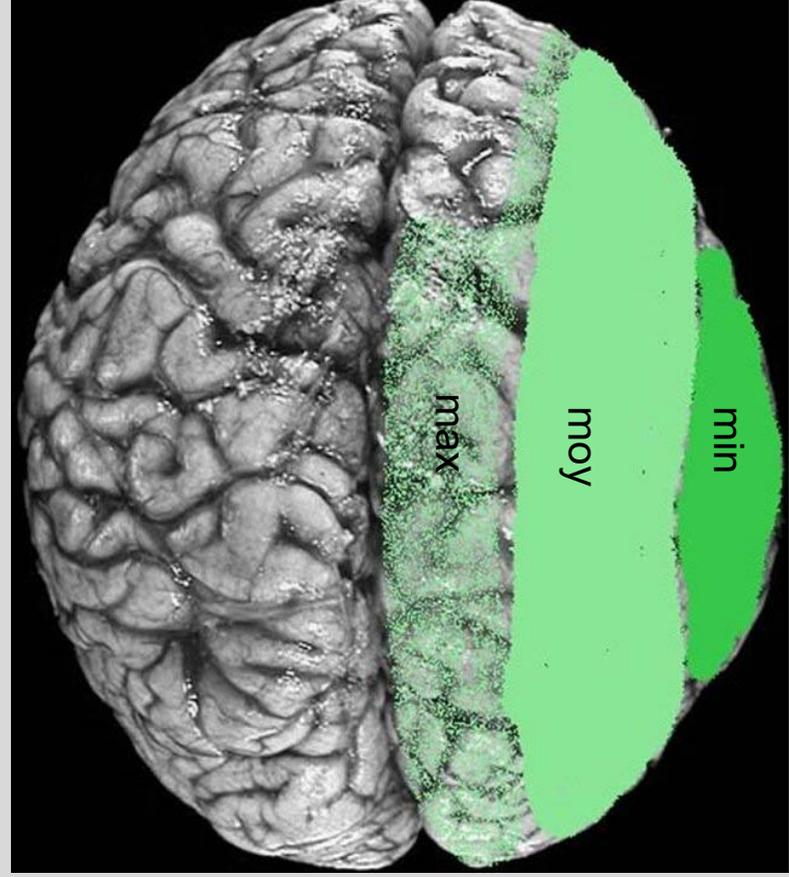

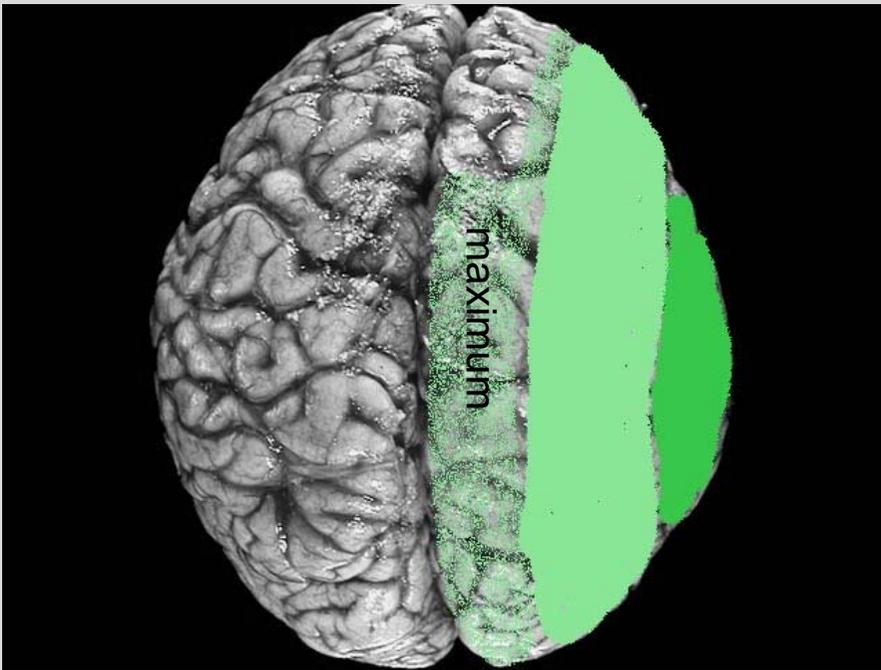

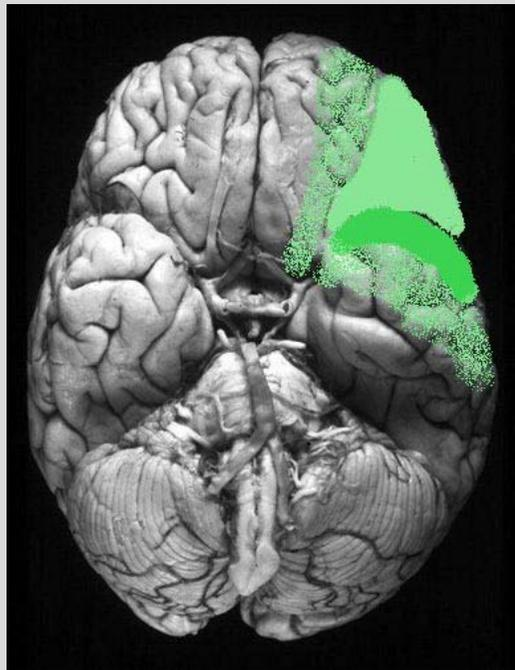

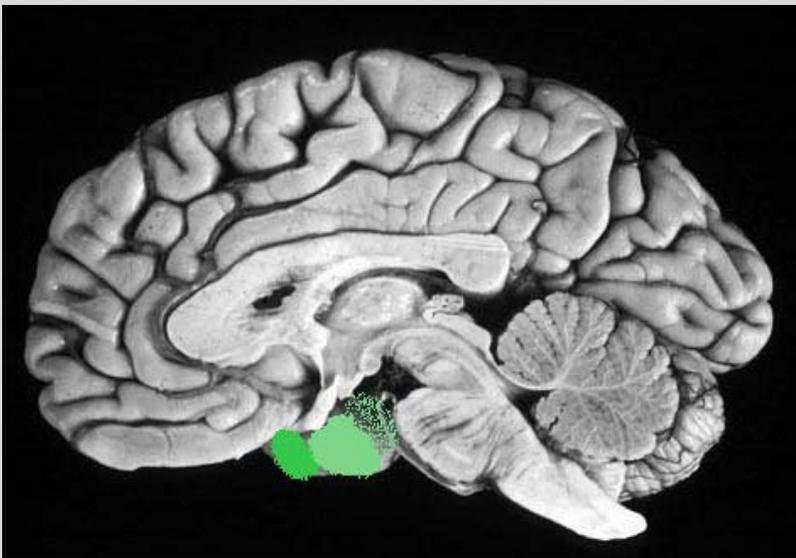

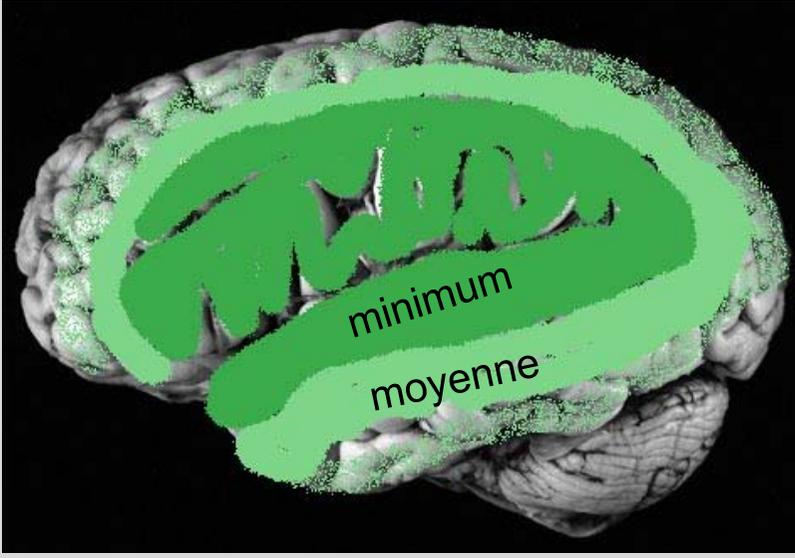

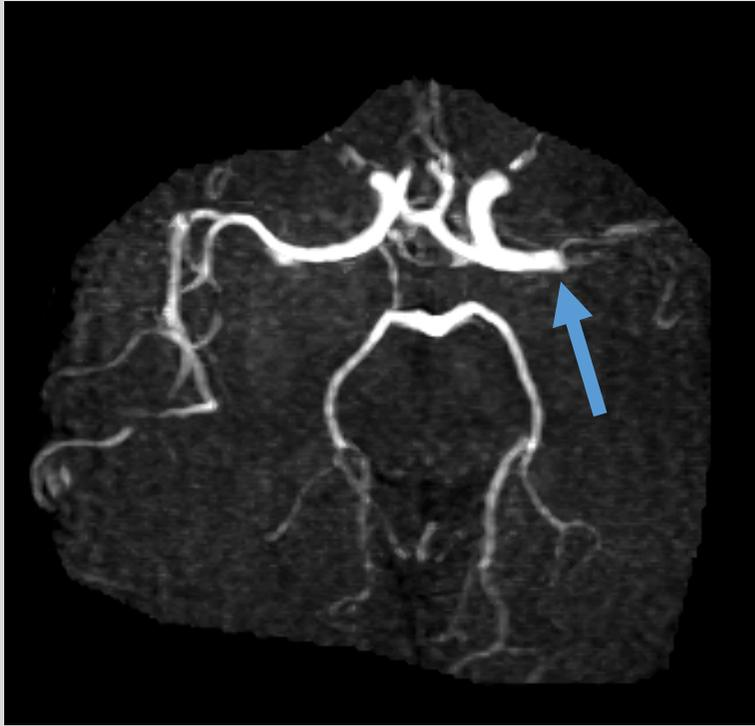

AVC ischémique sylvien
superficiel + profond

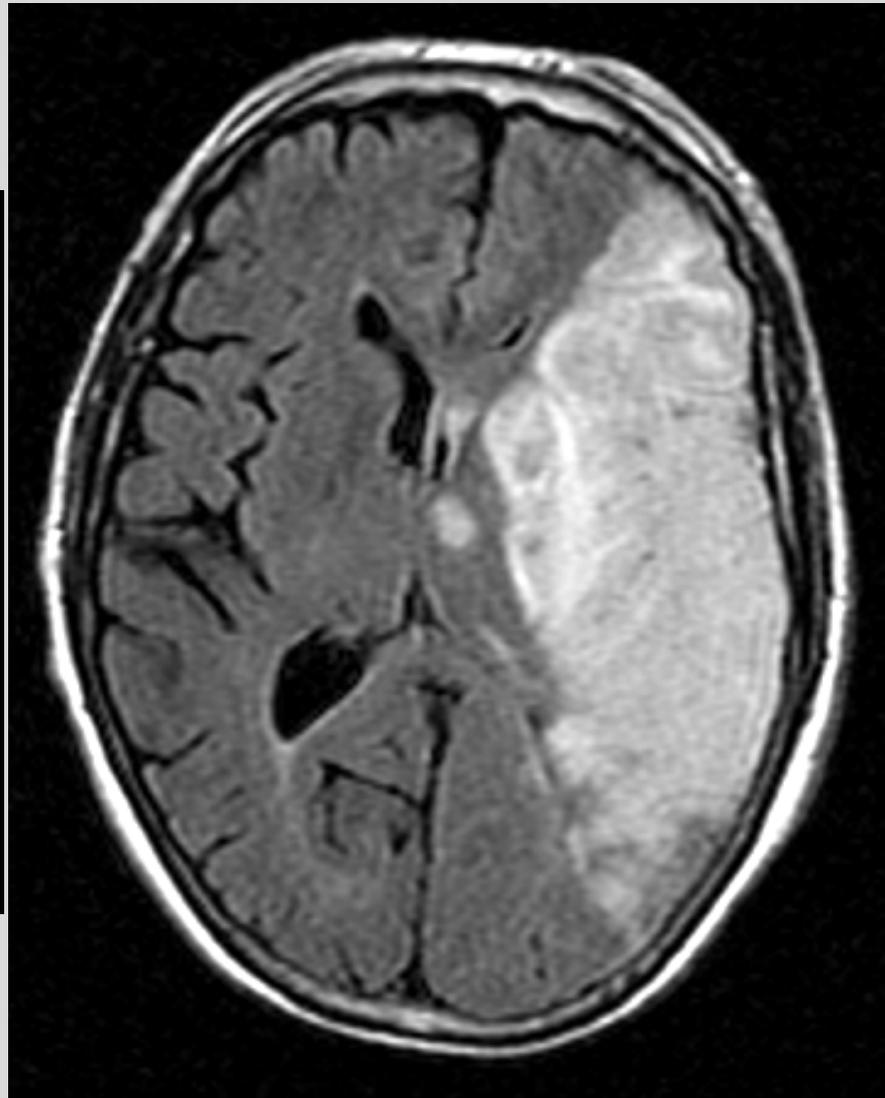

= AVC 'systematisé'

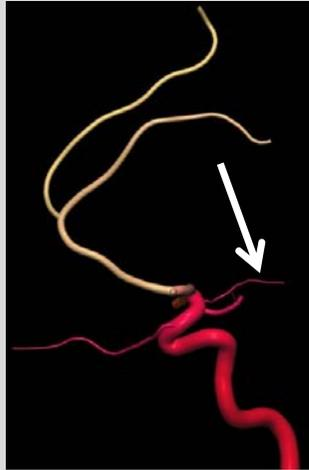

Territoire
Choroïdien
Antérieur
(AChA)

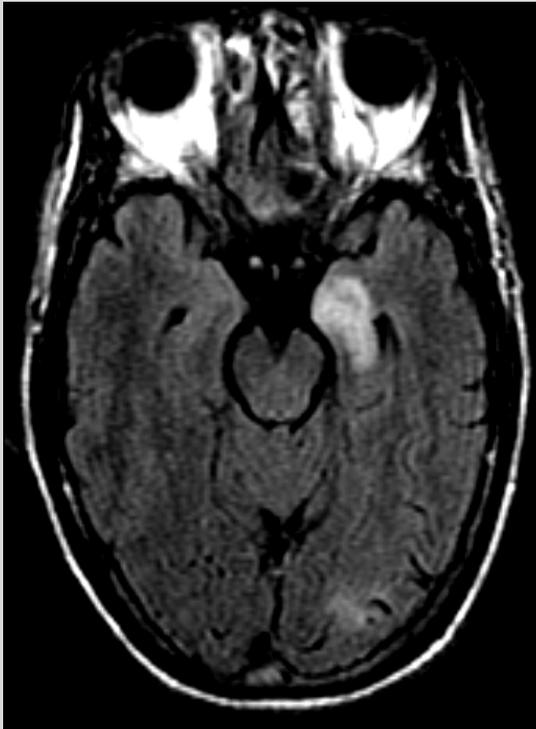

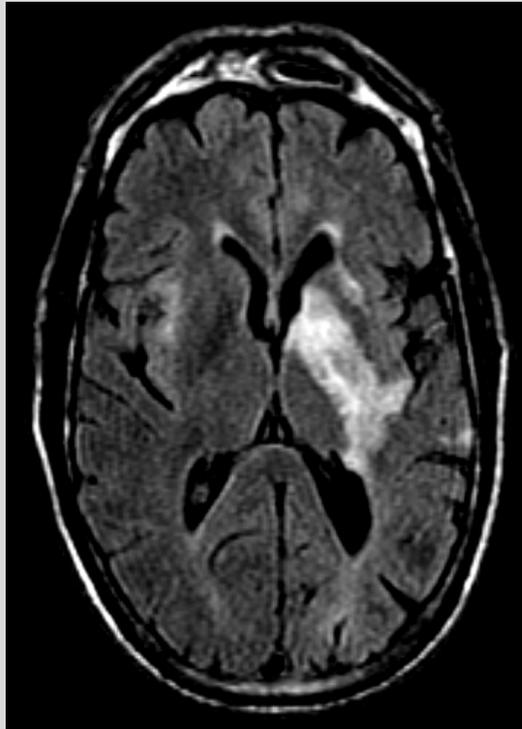

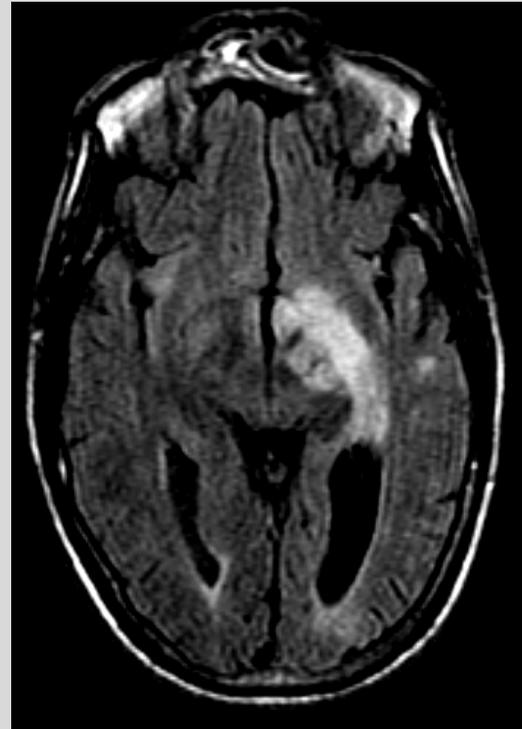

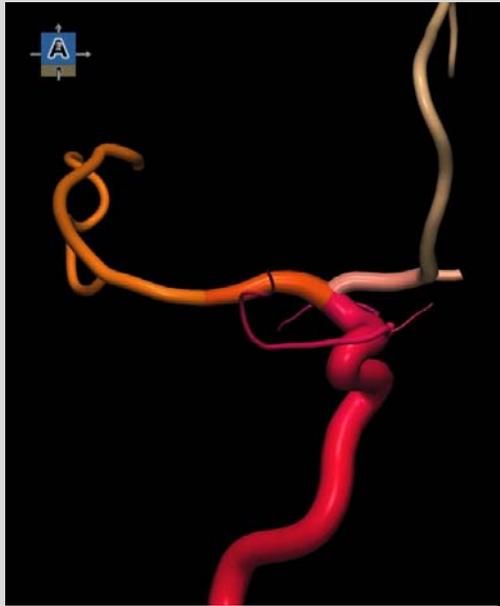

'T' carotidien interne



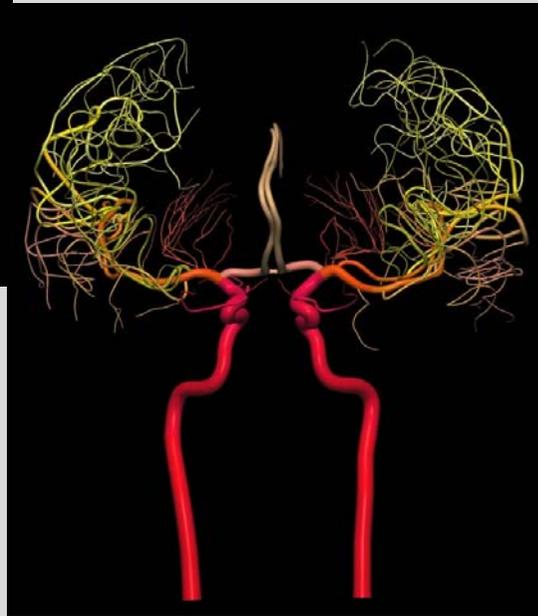

Arborescence
artérielle
latérale



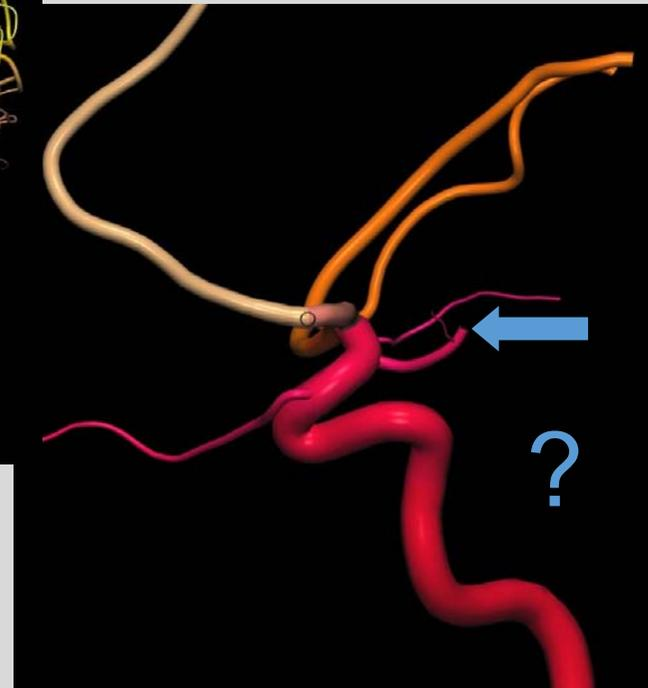

ACP

Artère Cérébrale Postérieure

Vue antérieure

Vue de profil

Tronc basilaire

Artères vertébrales

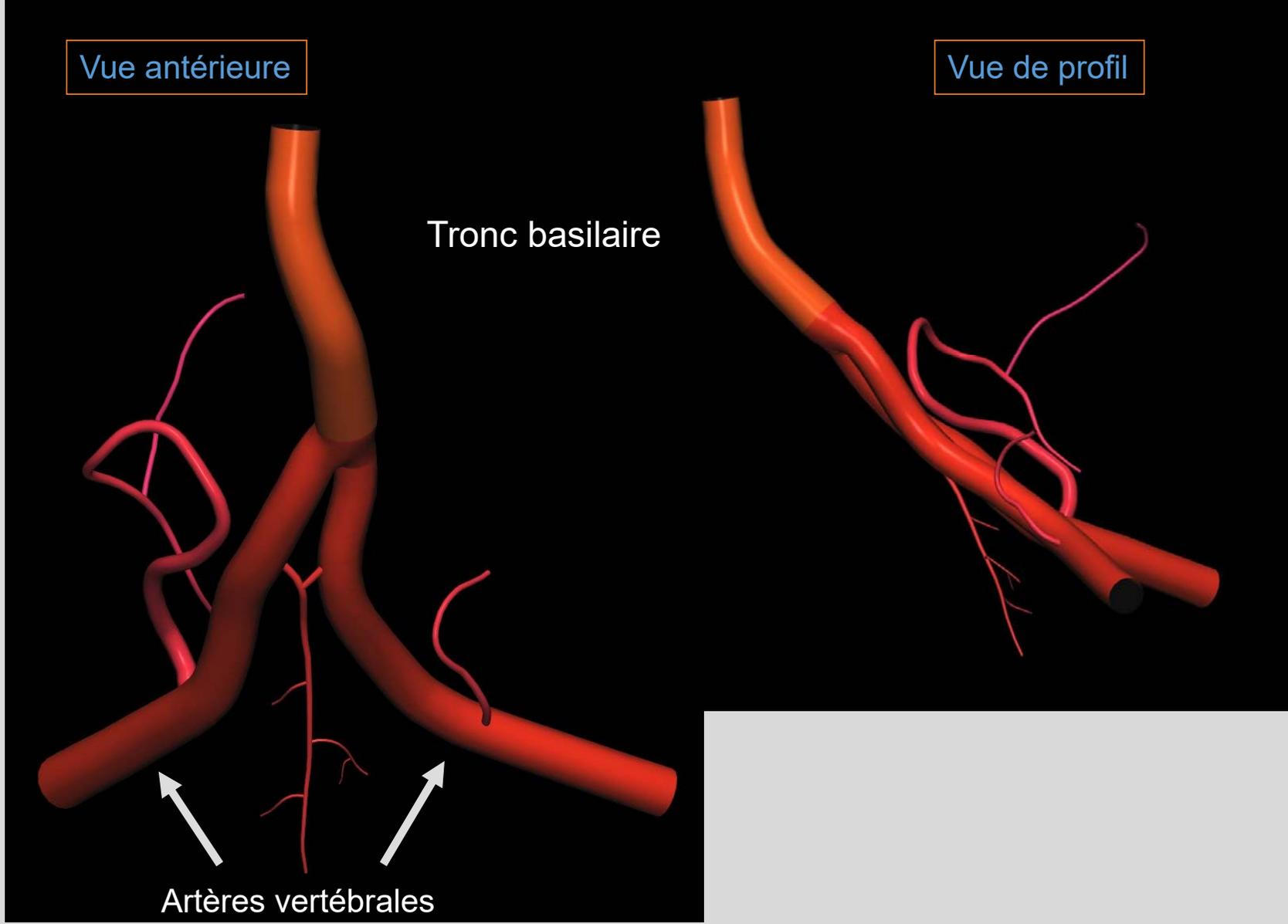

ASCA = Antero-Superior Cerebellar Artery (*artère cérébelleuse supérieure*)

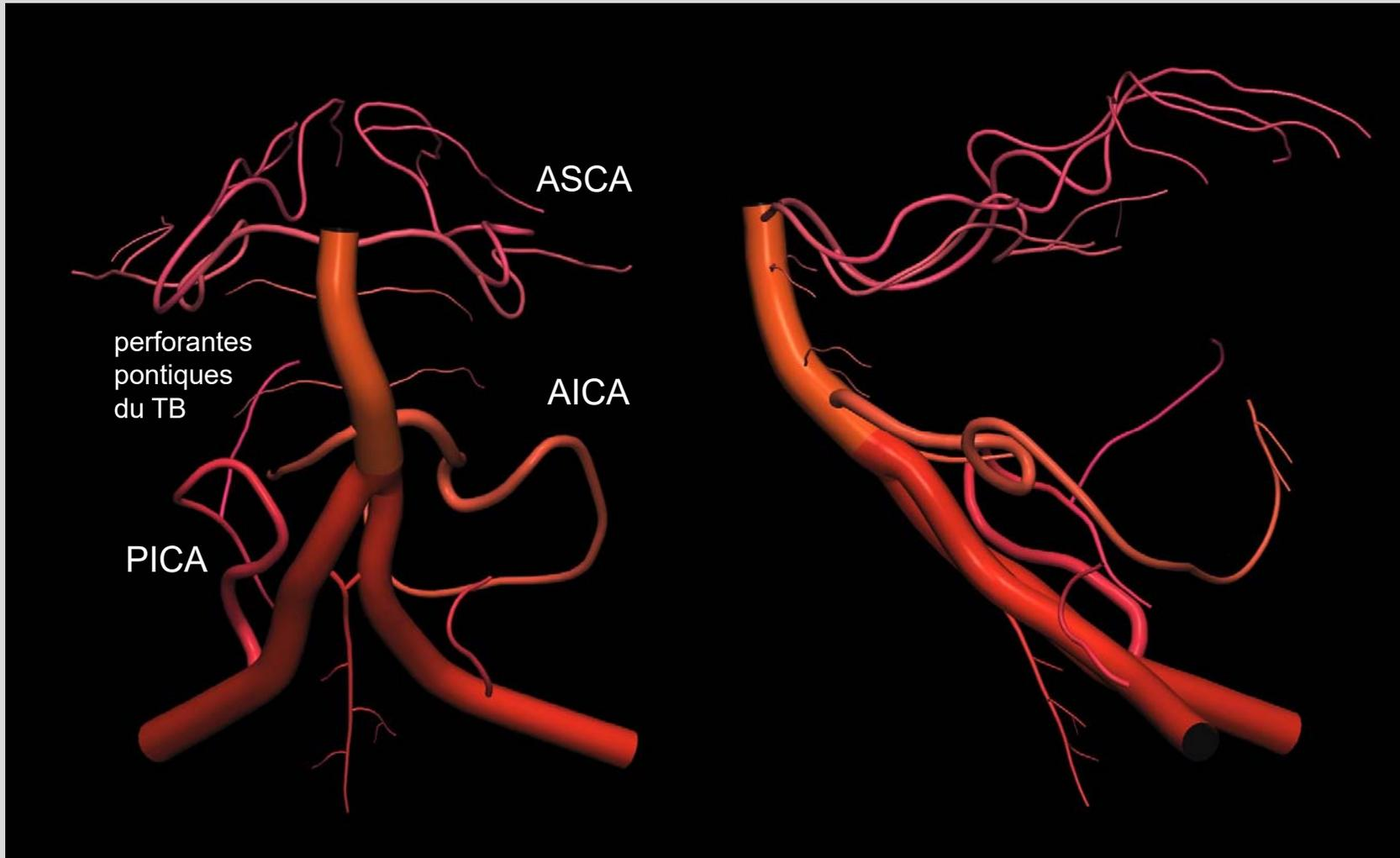

AICA = Antero-Inferior Cerebellar Artery (*artère cérébelleuse moyenne*)

Sommet du tronc basilaire

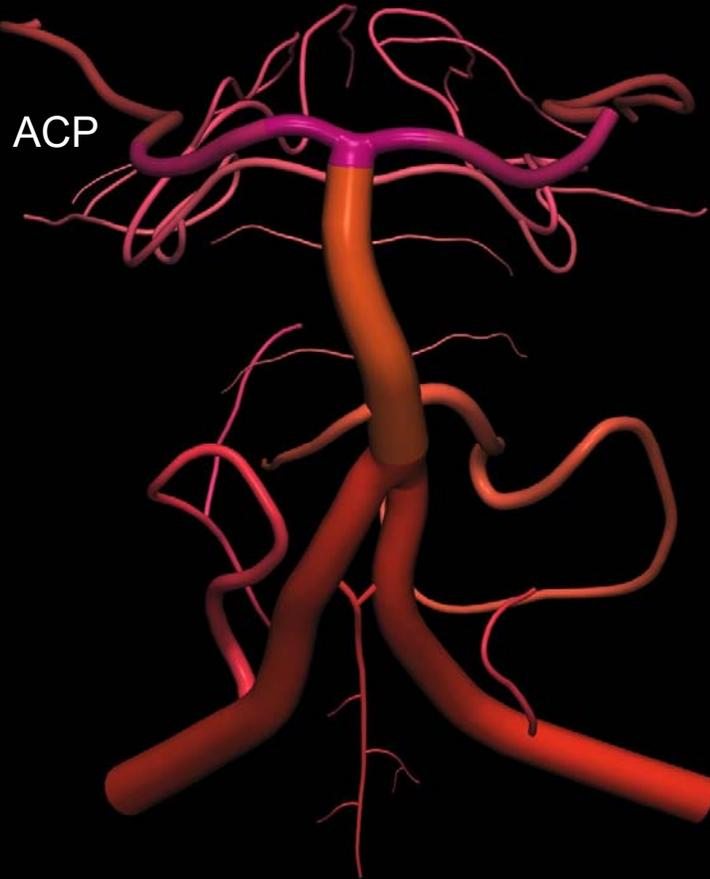

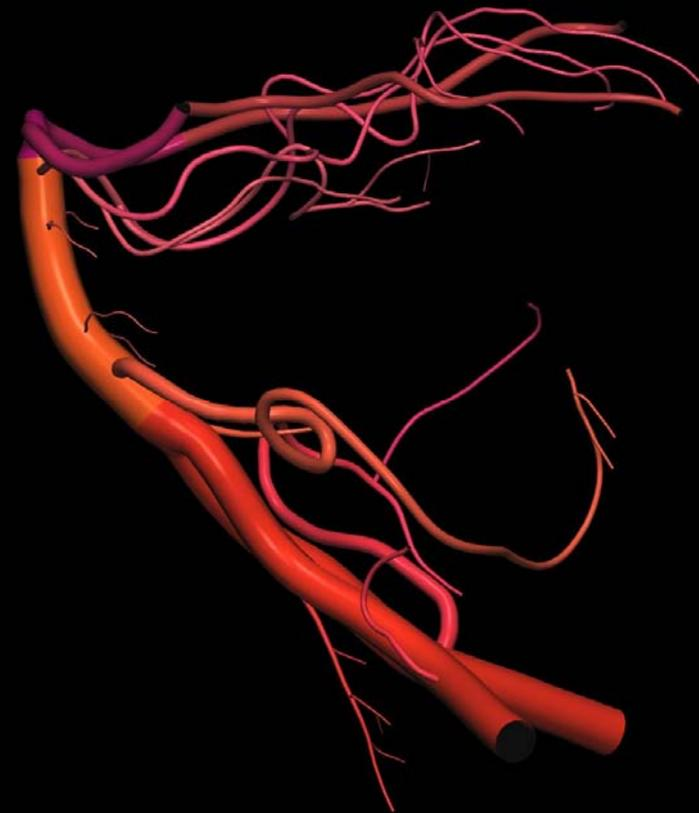

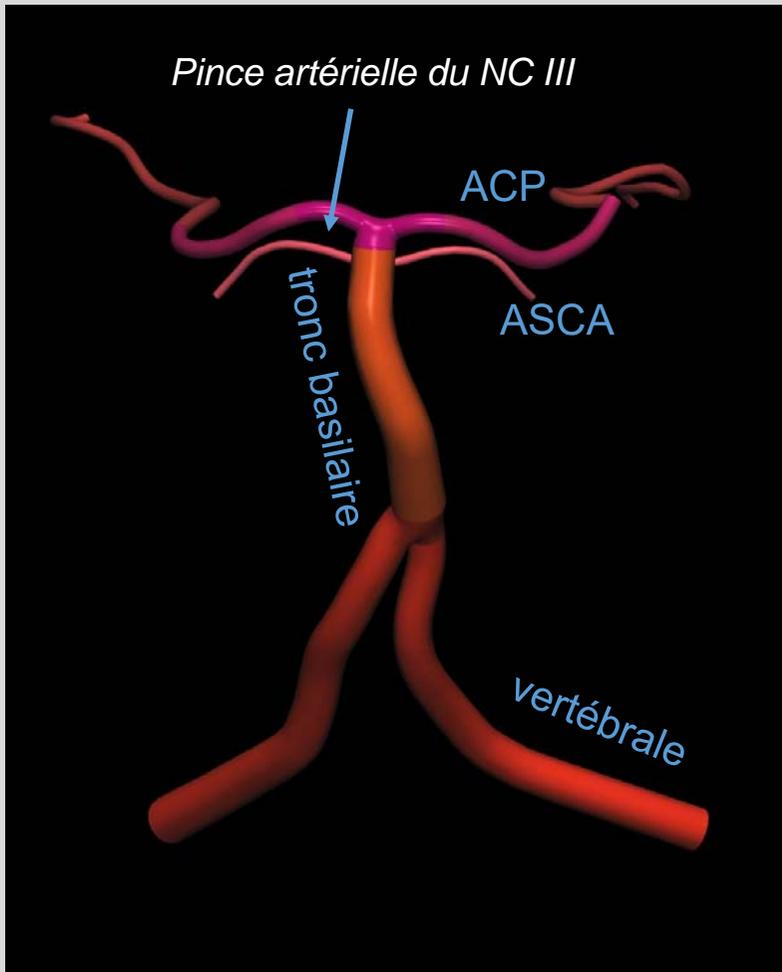

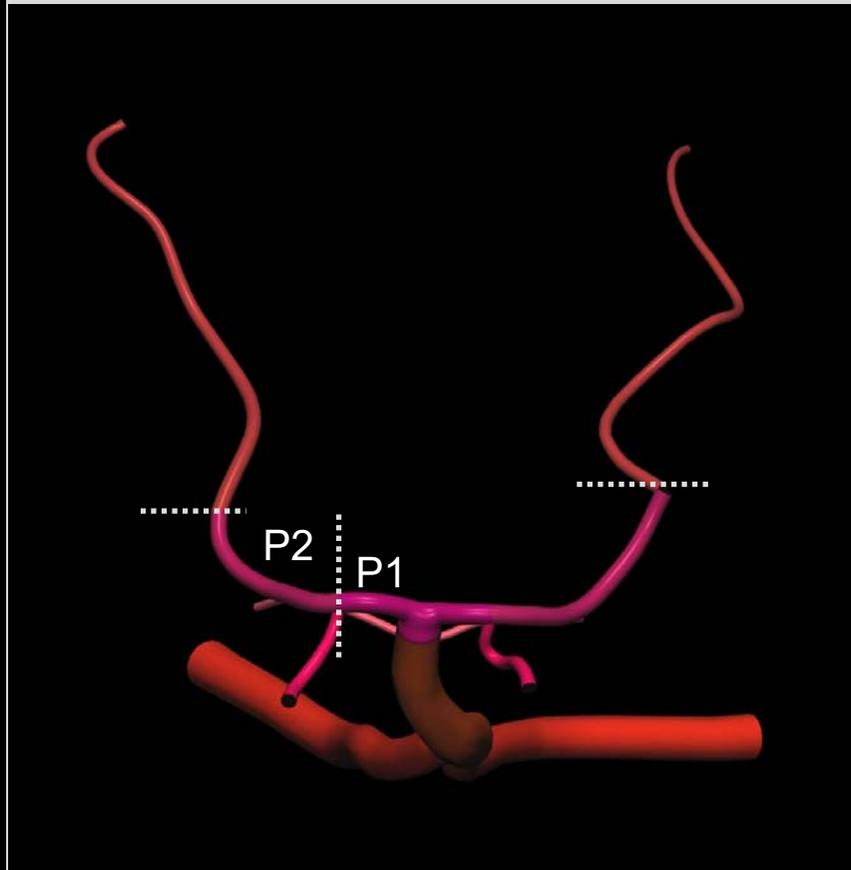

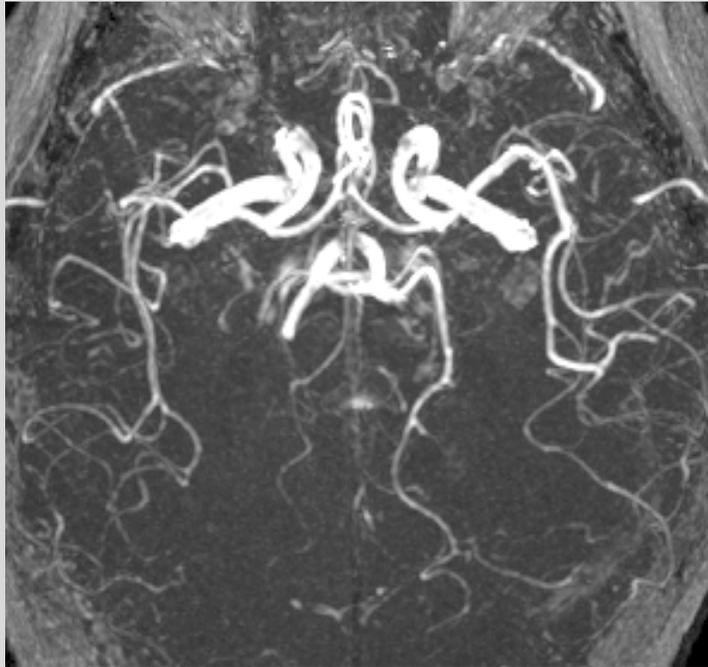

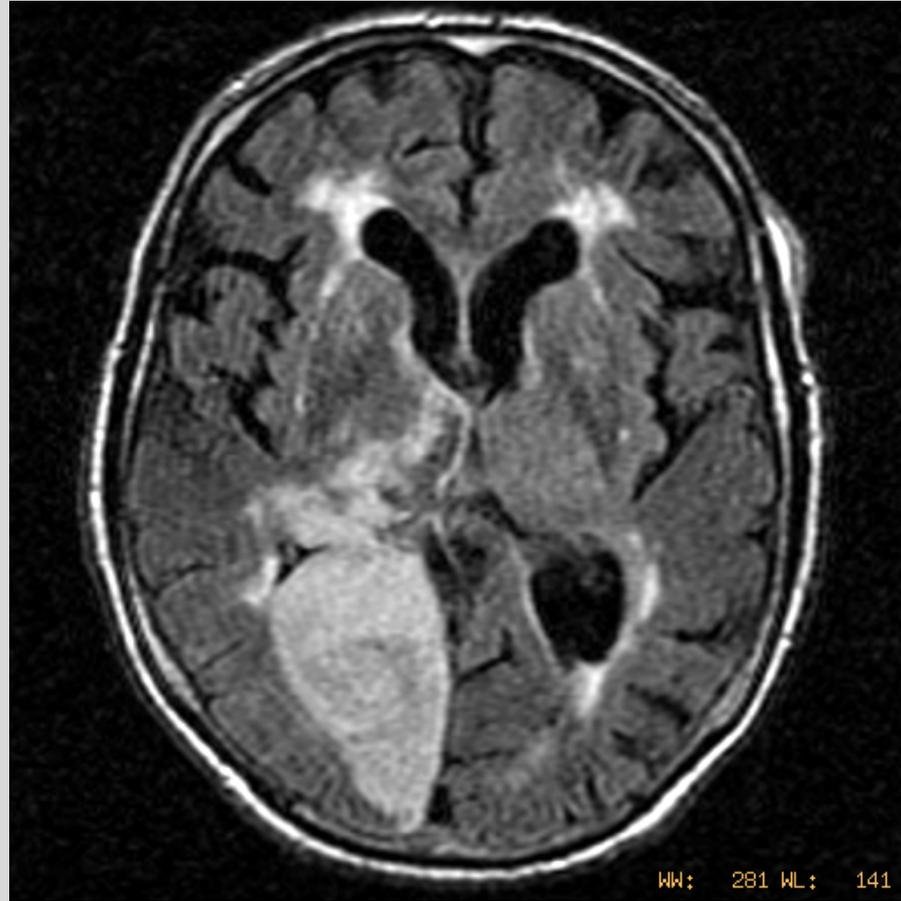

AVC ischémique aigu ACP

AVC ischémique aigu



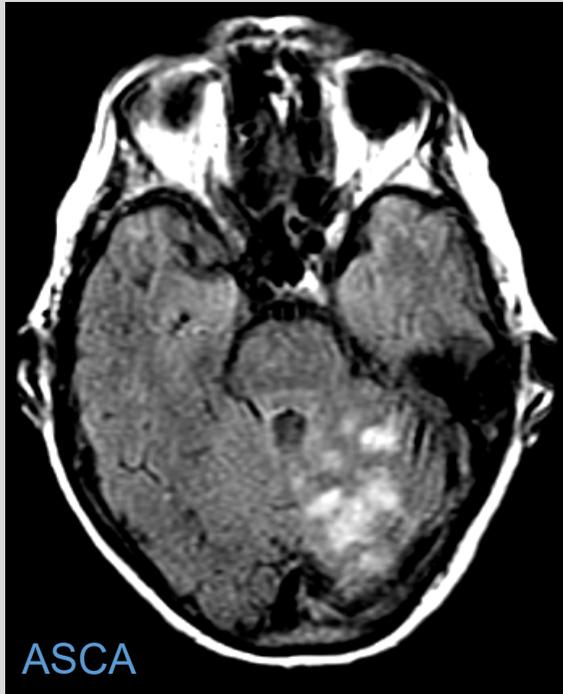

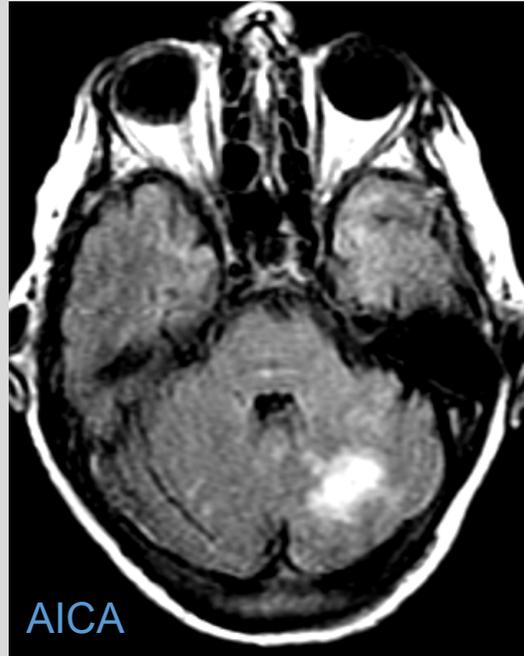

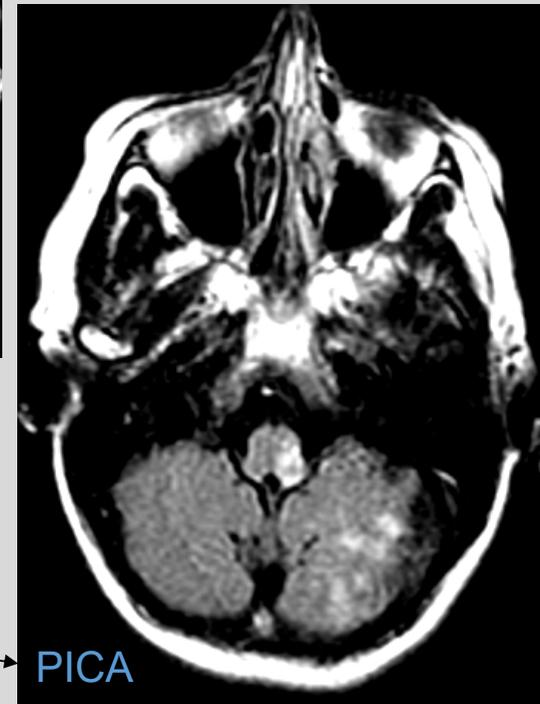

territorialité





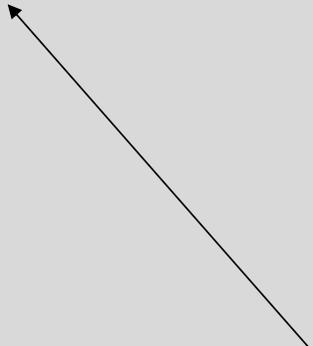

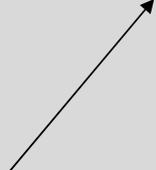

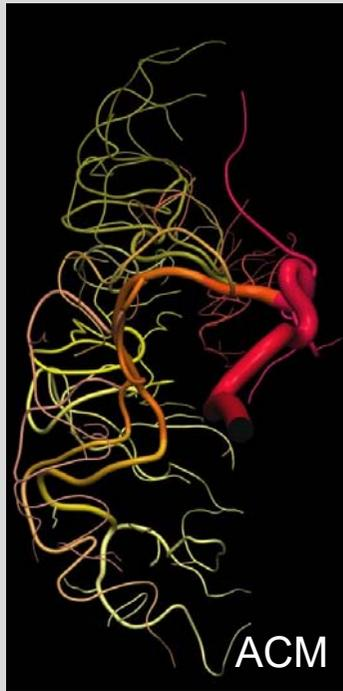

ACM



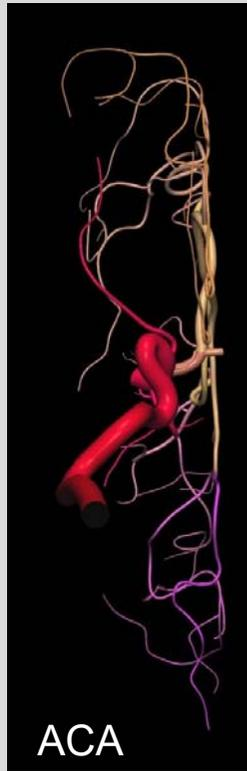

ACA



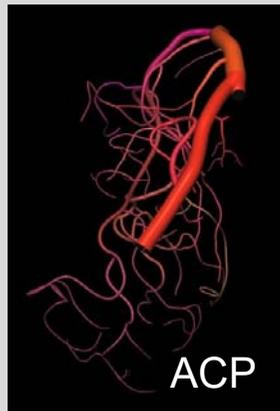

ACP



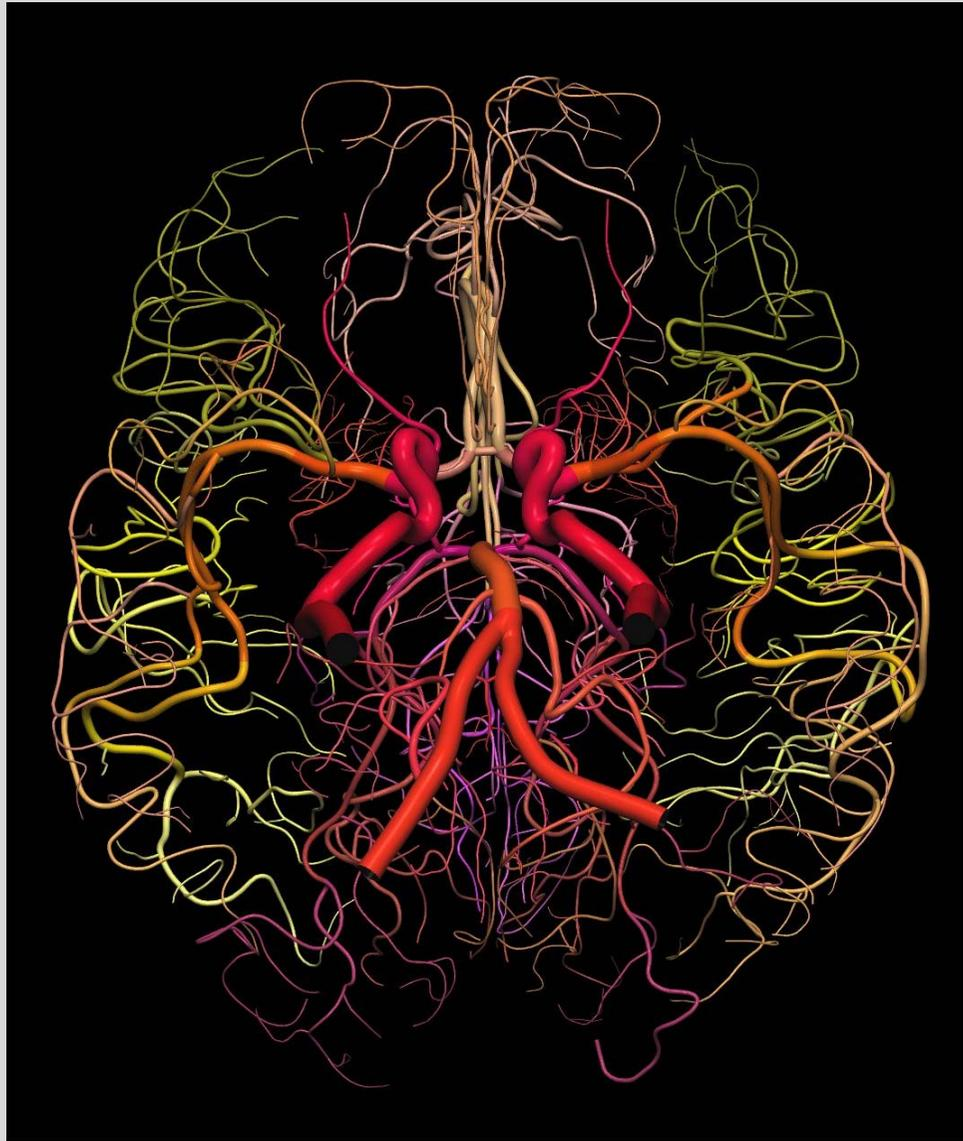

Polygone artériel de la base du crâne

