

Cas 1

Femme de 63 ans. Doul. abdo. et lombalgies basses inflammatoires depuis 4 jours



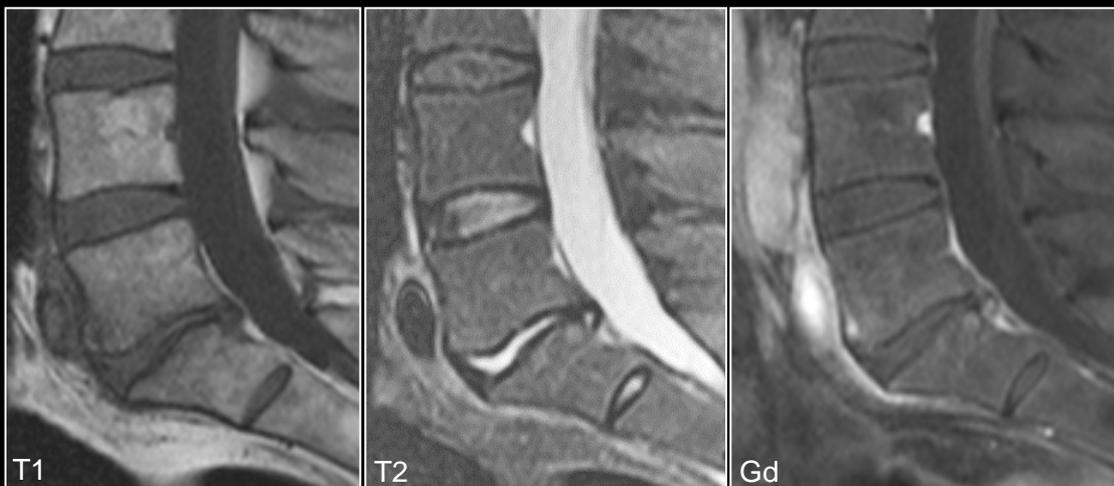

Cas 2

Femme de 44 ans. Dorsalgies inflammatoires depuis 4 jours



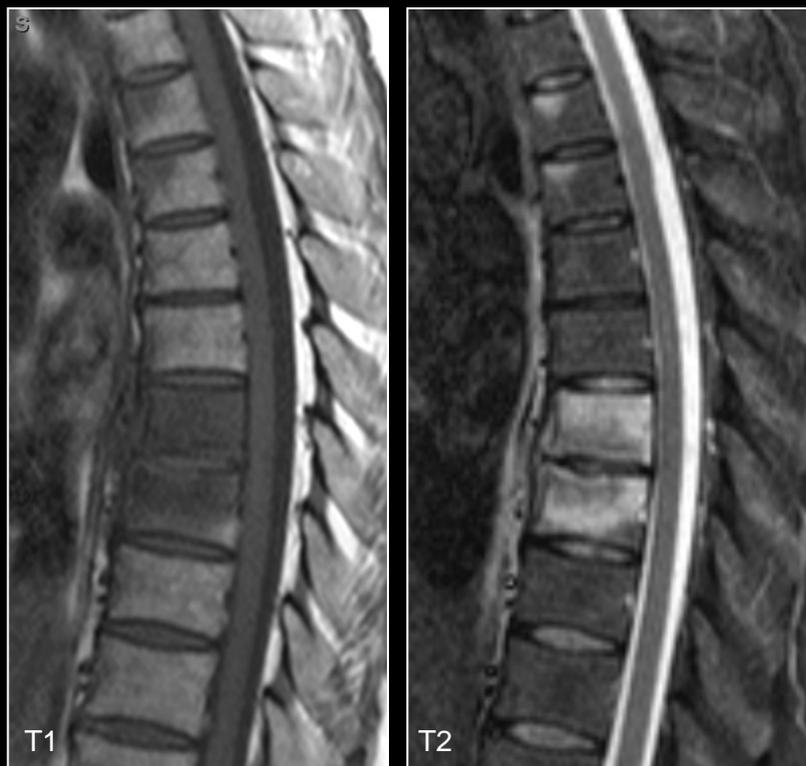

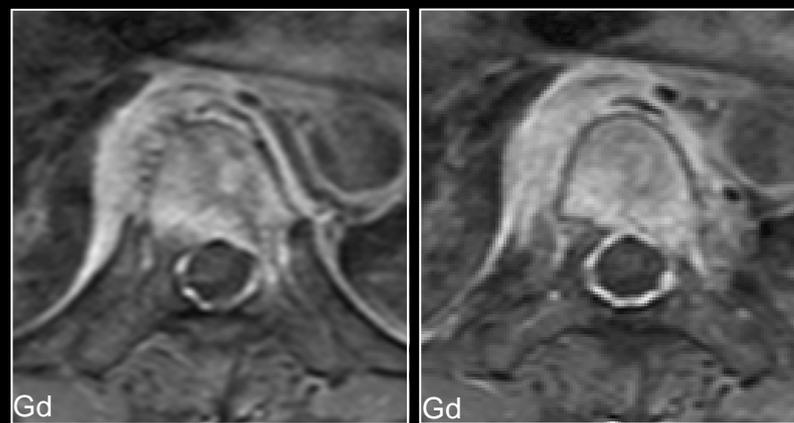

Cas 3

Homme de 22 ans. Rachialgies intenses inflammatoires



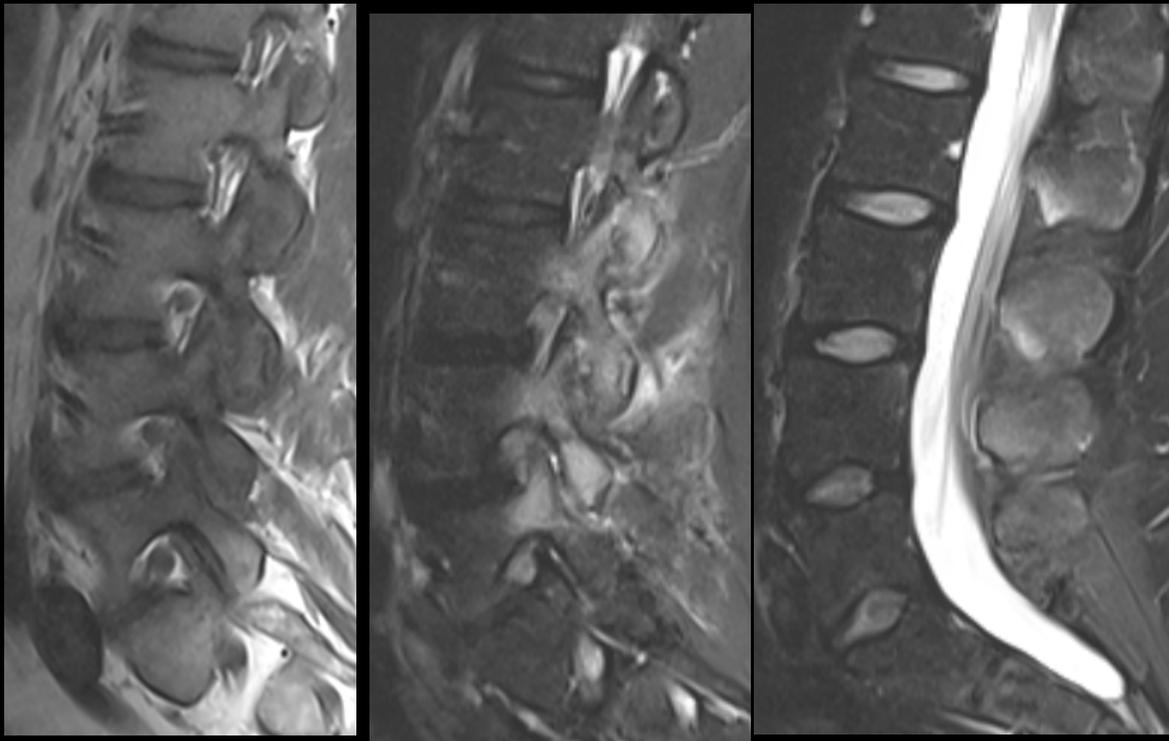

Cas 4

Homme de 16 ans. Suspicion de spondylodiscite



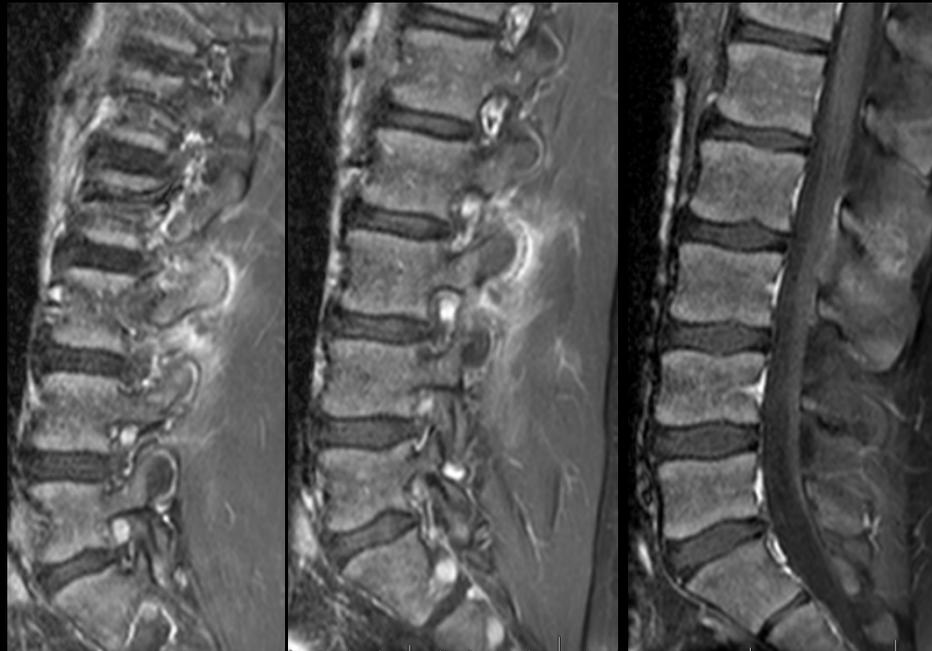

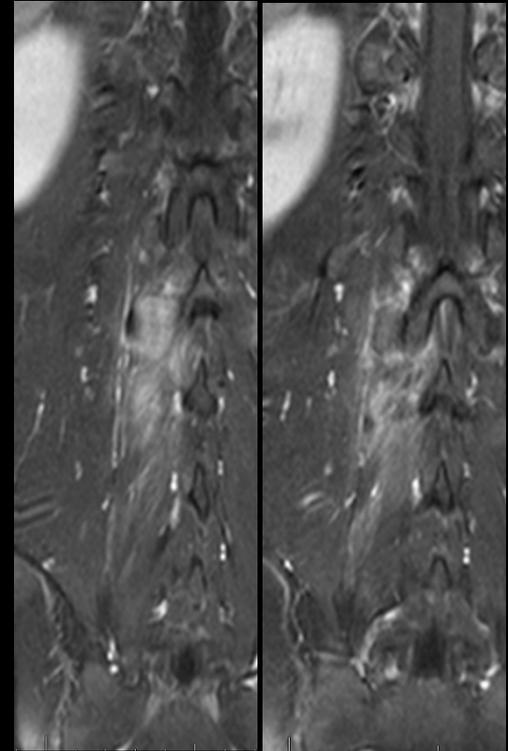

Cas 5

Jeune homme de 16 ans. Lombalgies inflammatoires



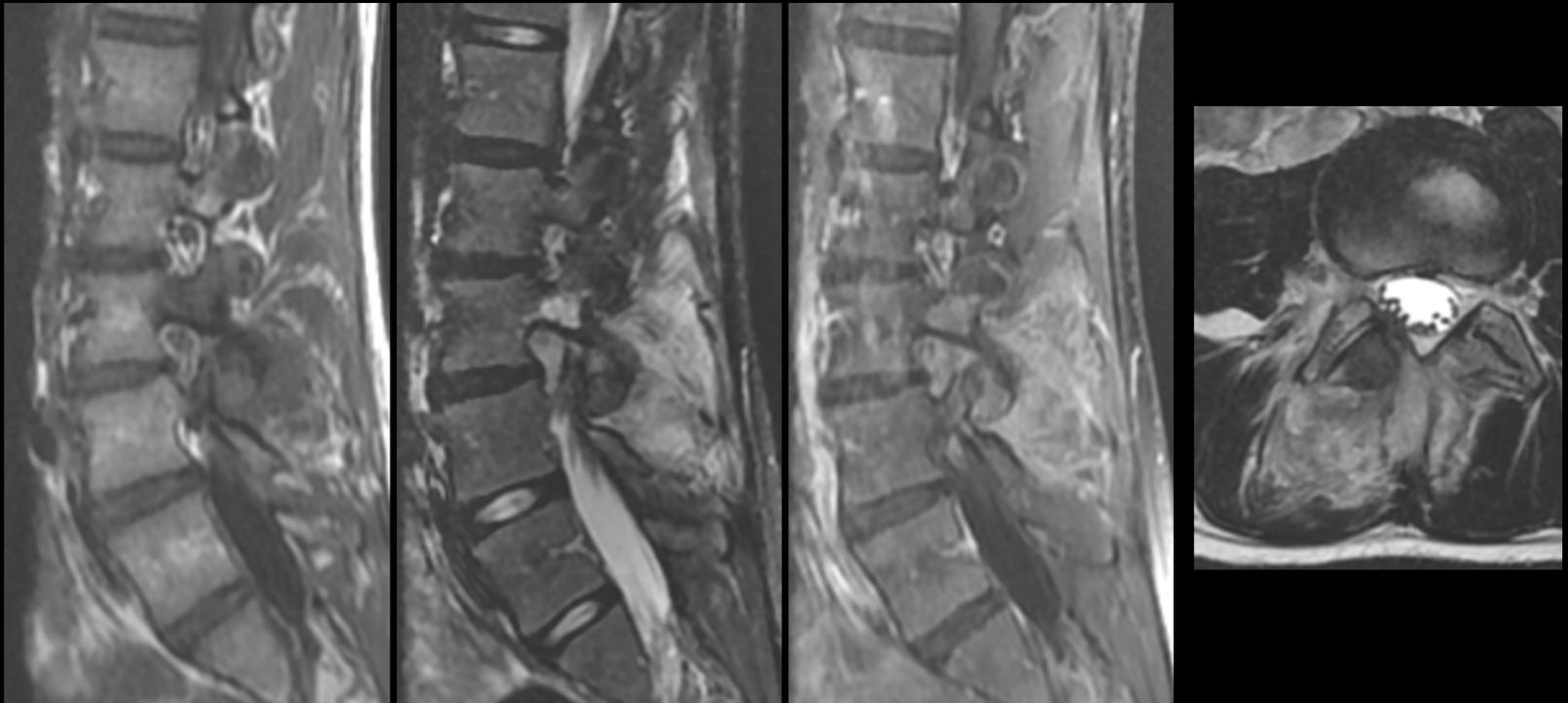

Cas 6

Homme de 55 ans. Suspicion de spondylodiscite



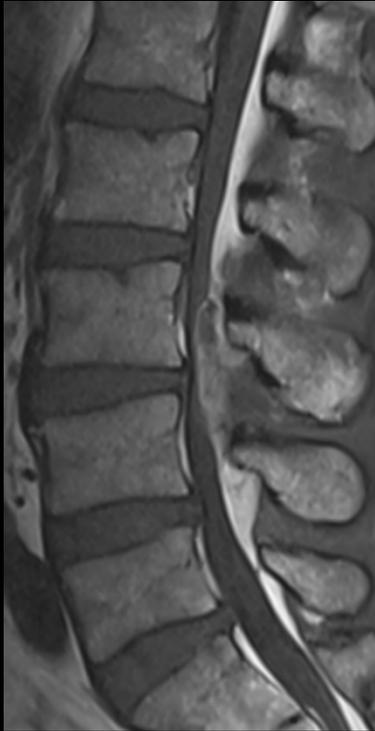

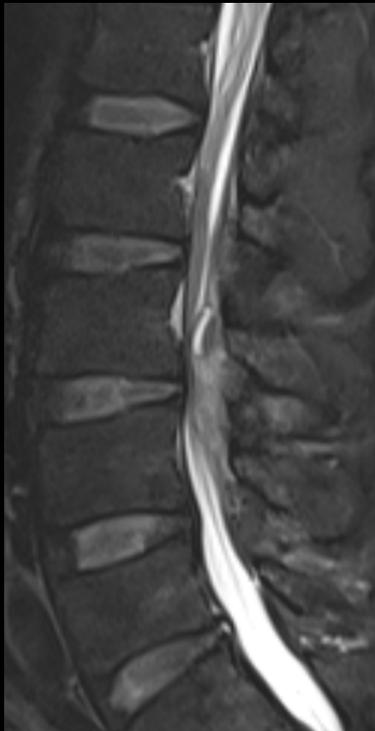

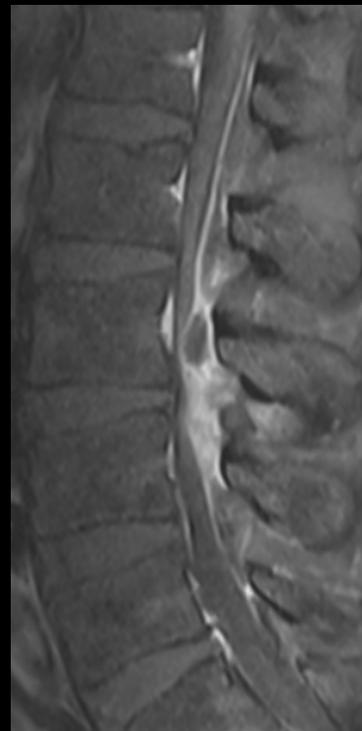

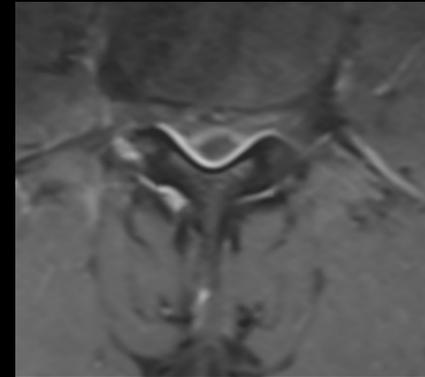

Cas 7

Homme de 69 ans. Suspicion de spondylodiscite



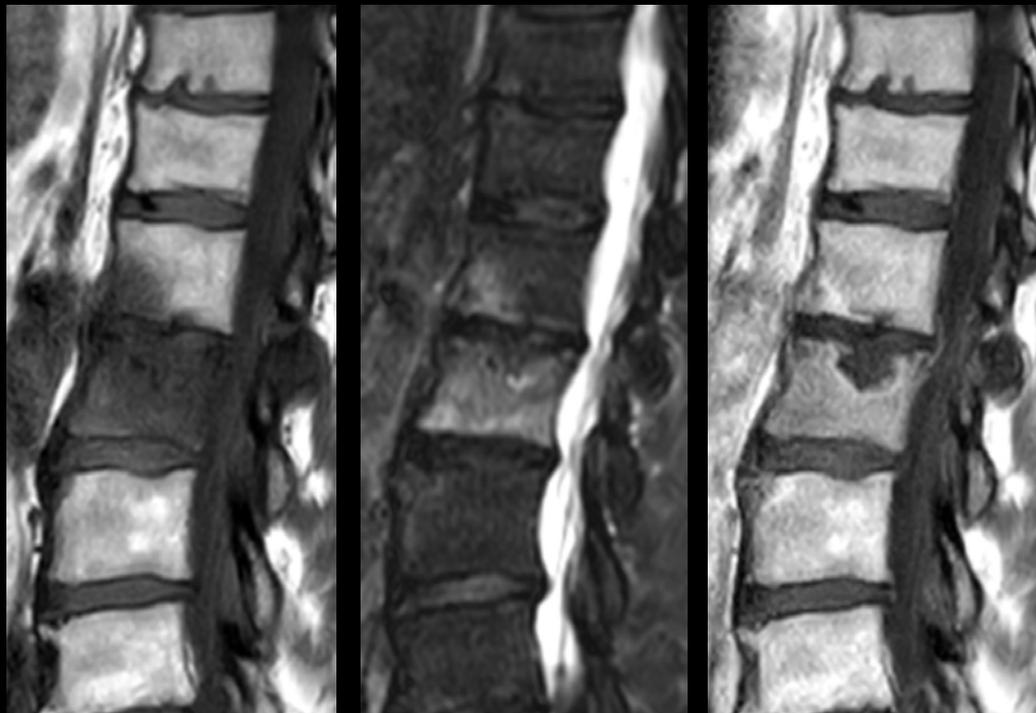

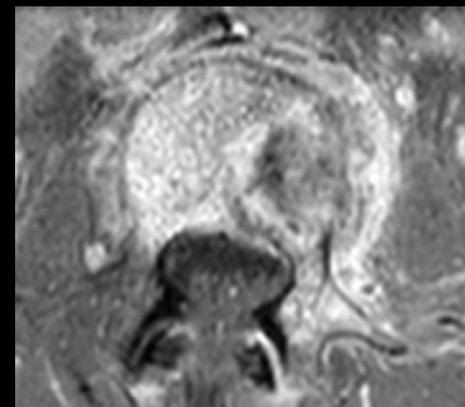

Cas 8

Femme de 65 ans, lombalgies inflammatoires

